REI artery CTO -
endoluminal reconstruction
with iliac kissing stent technique
for bifurcation reconstruction

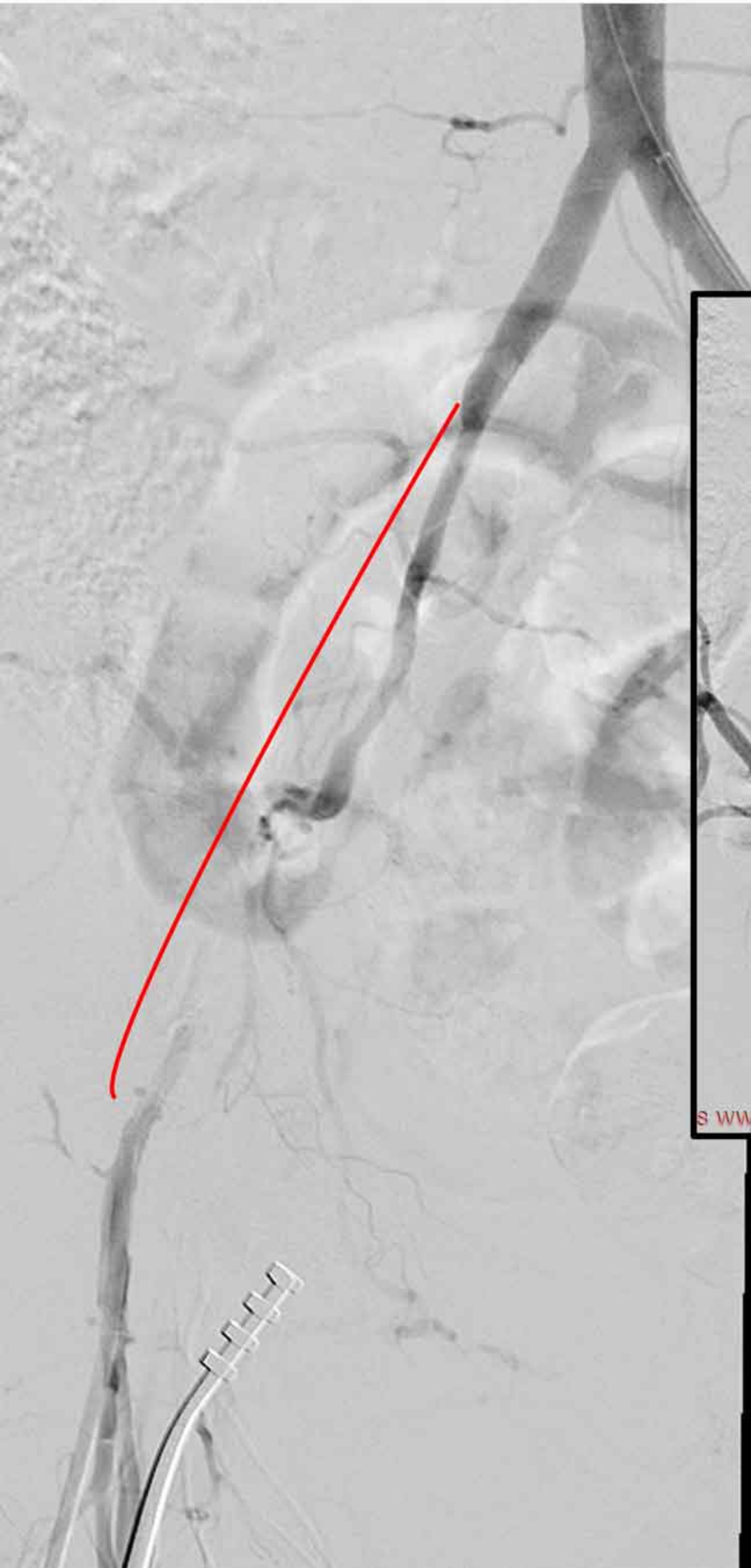

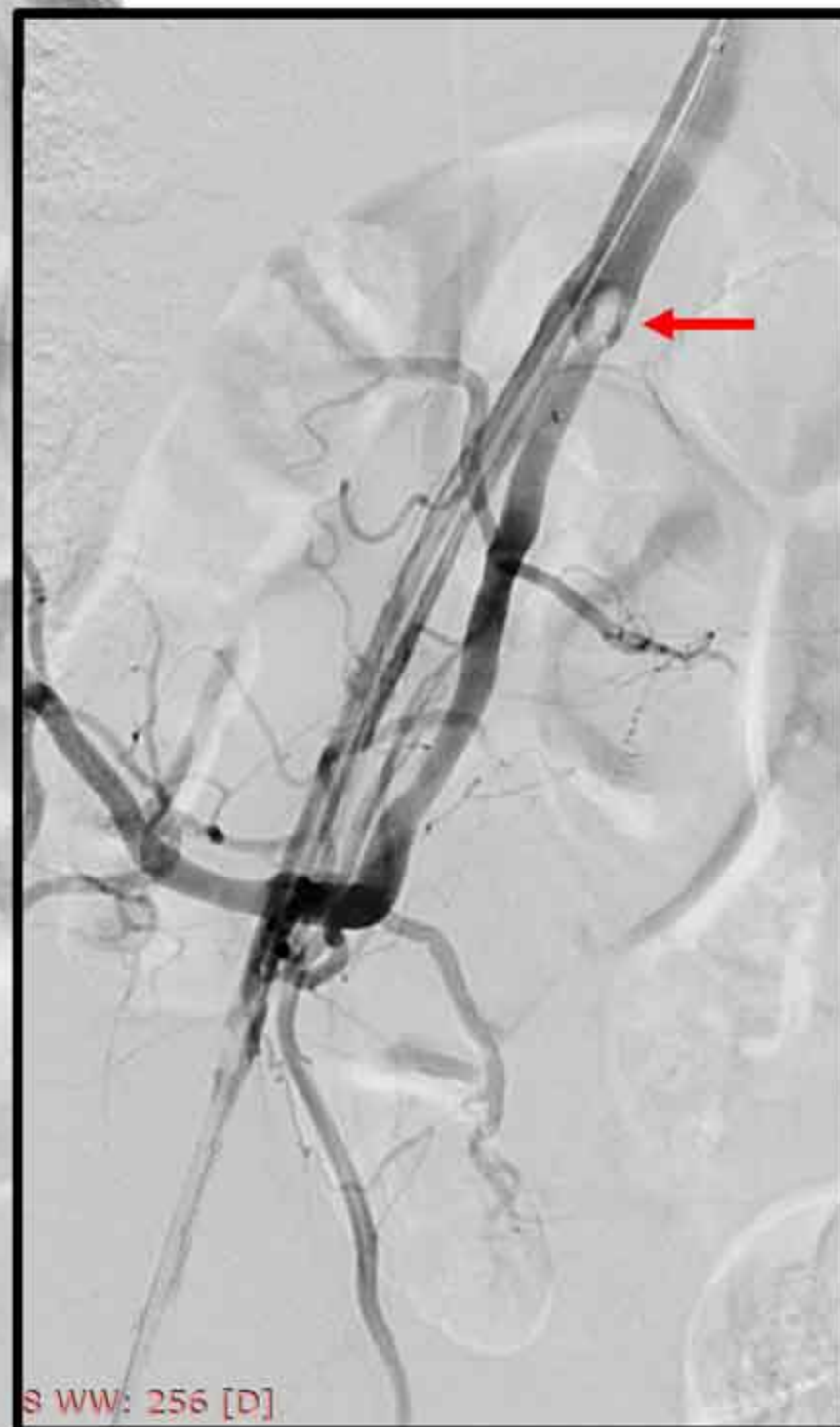

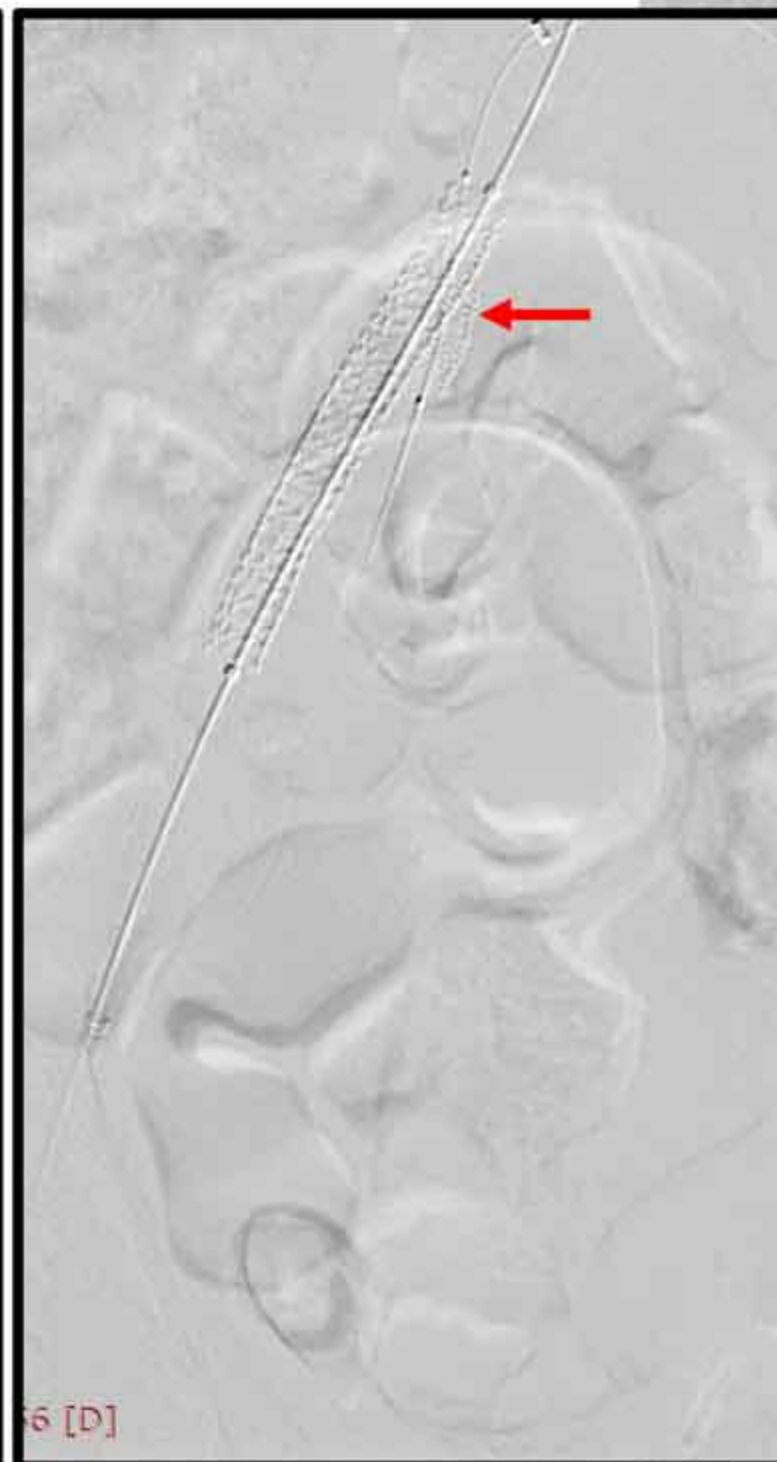

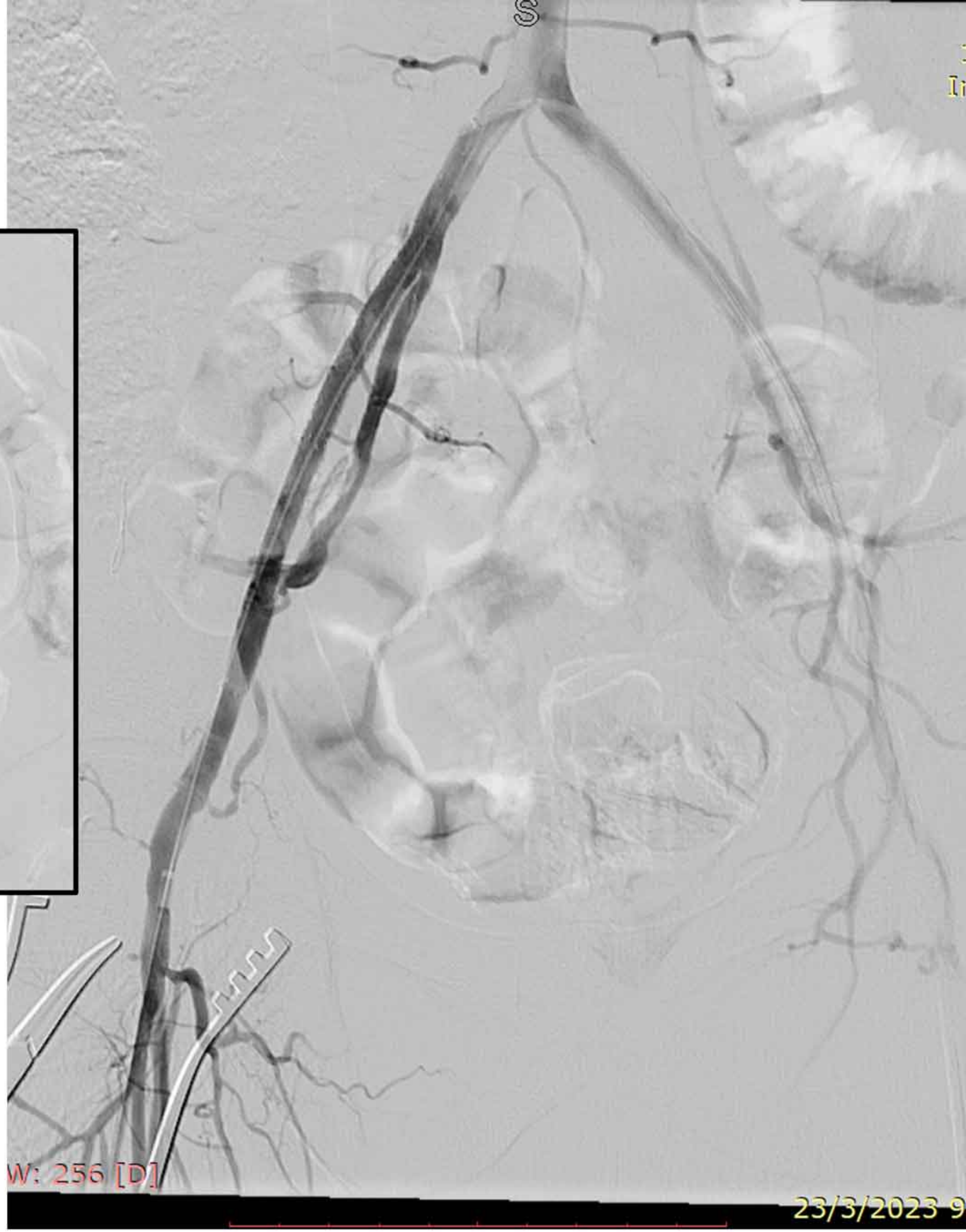

Χρόνια απόφραξη
δε εξω λαγονίου αρτηρίας
Ενδαγγειακή αποκατάσταση
με τεχνική "kissing stent"





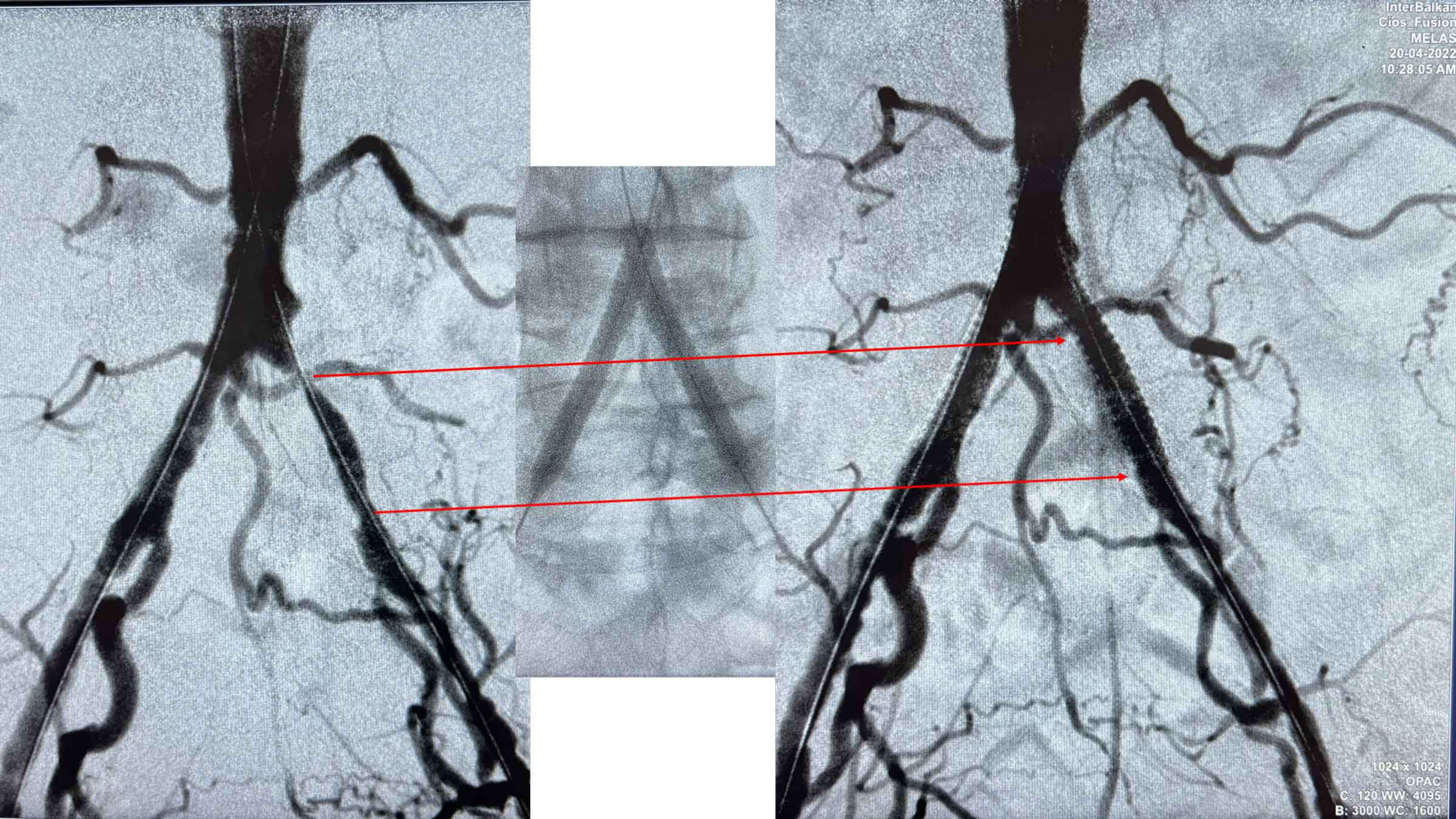

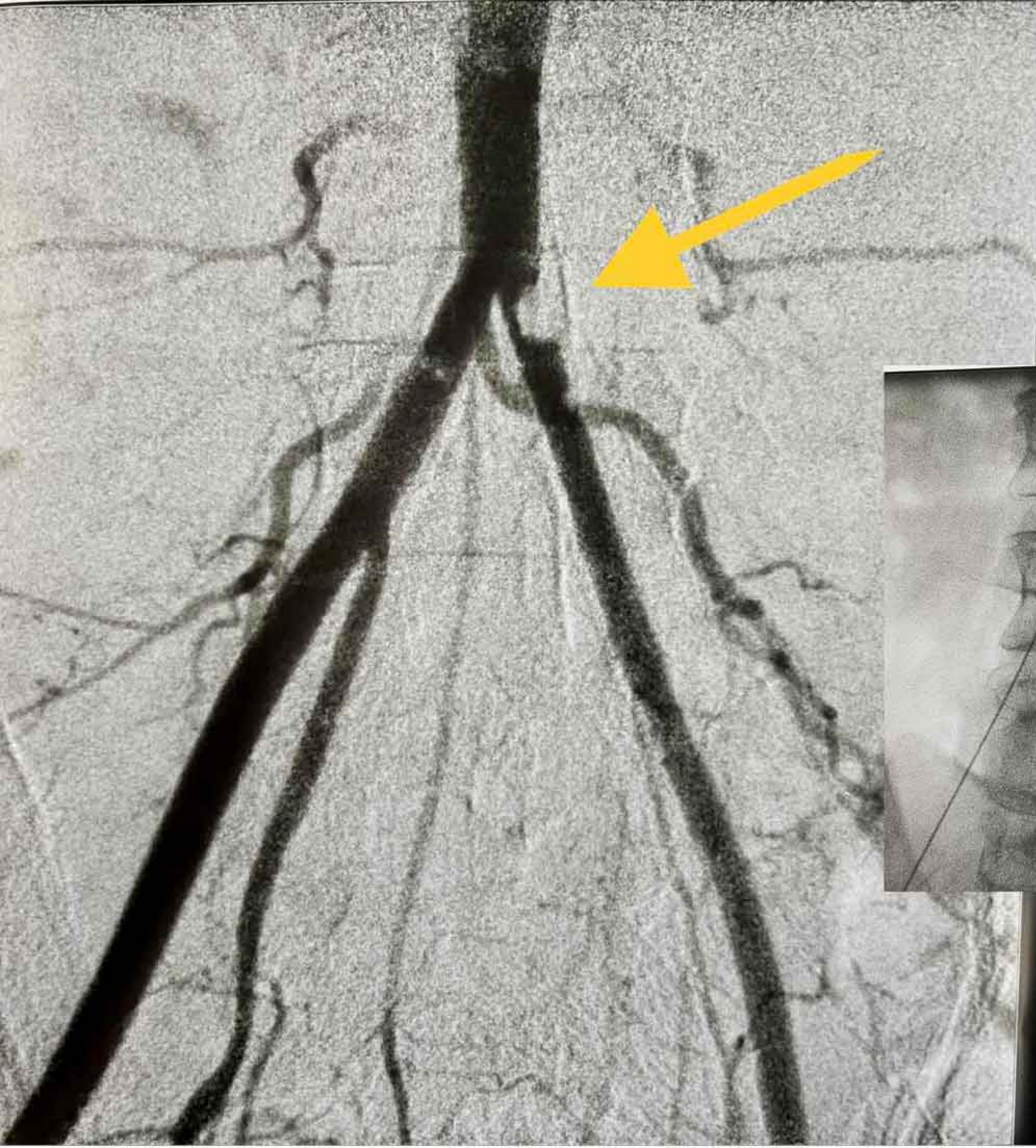

InterBalkan
MELAS
01-12-2022
8:29:19 AM



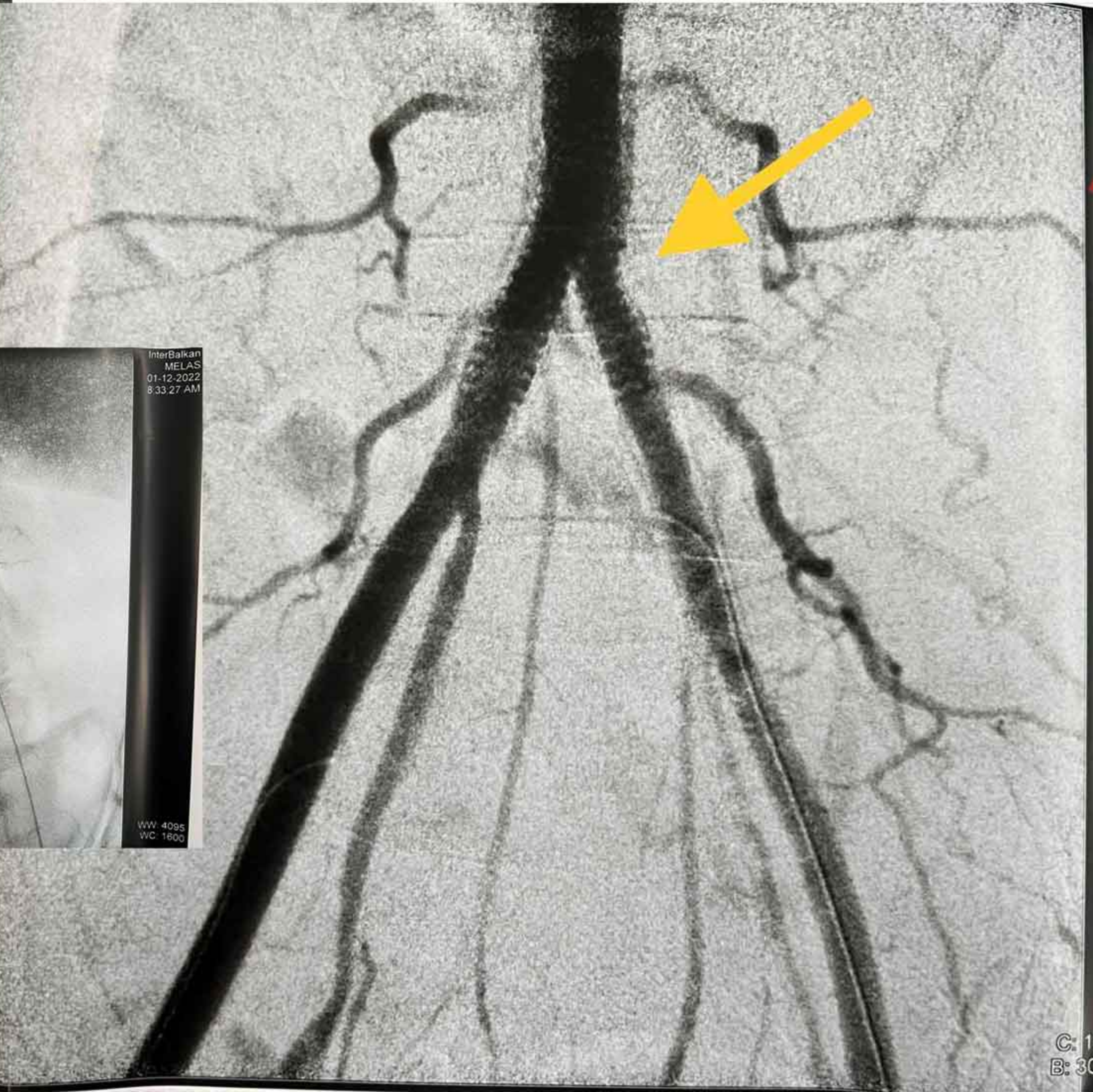

InterBalkan
MELAS
01-12-2022
8:36:52 AM



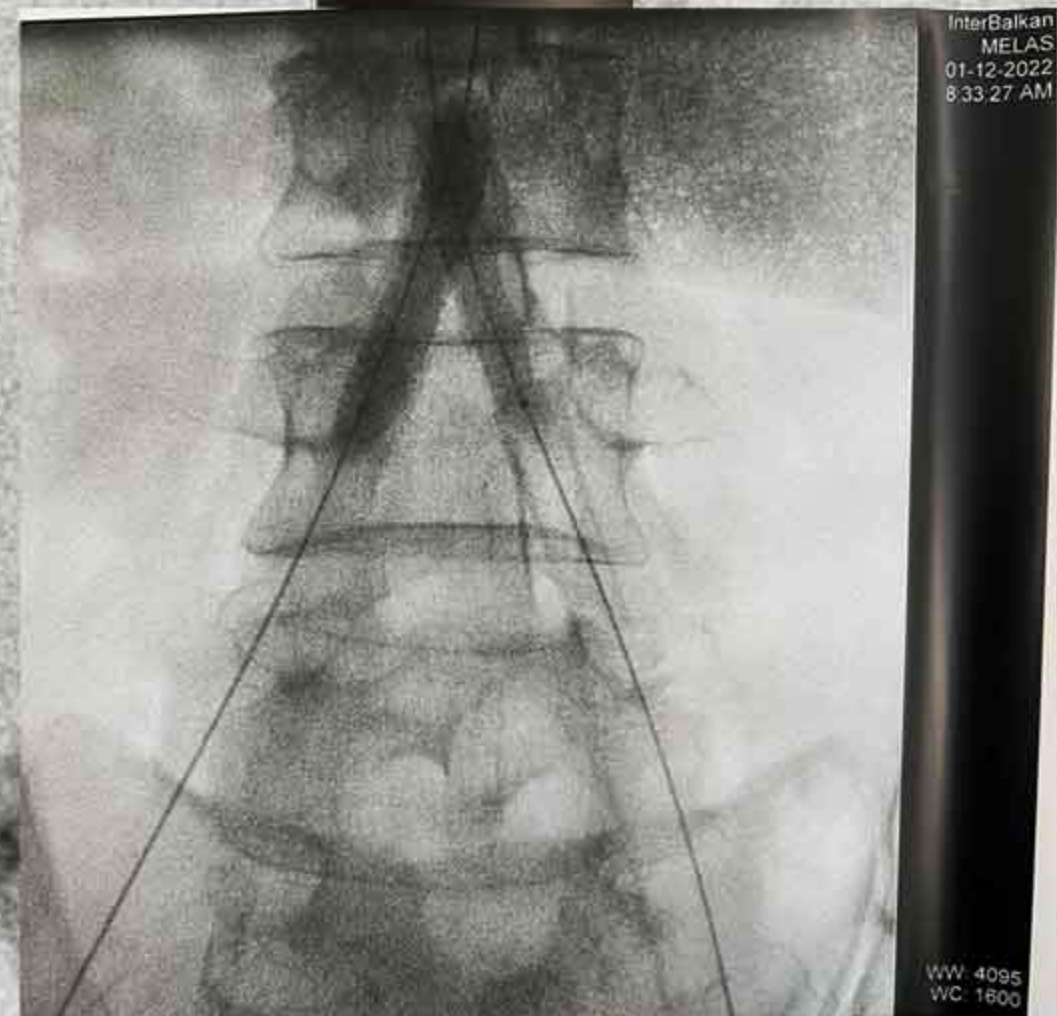

InterBalkan
MELAS
01-12-2022
8:33:27 AM
WW 4095
WC 1600

Mask#1
C: 120
B: 3000

Mask#1
C: 120 WW: 4095
B: 3000 WC: 1600

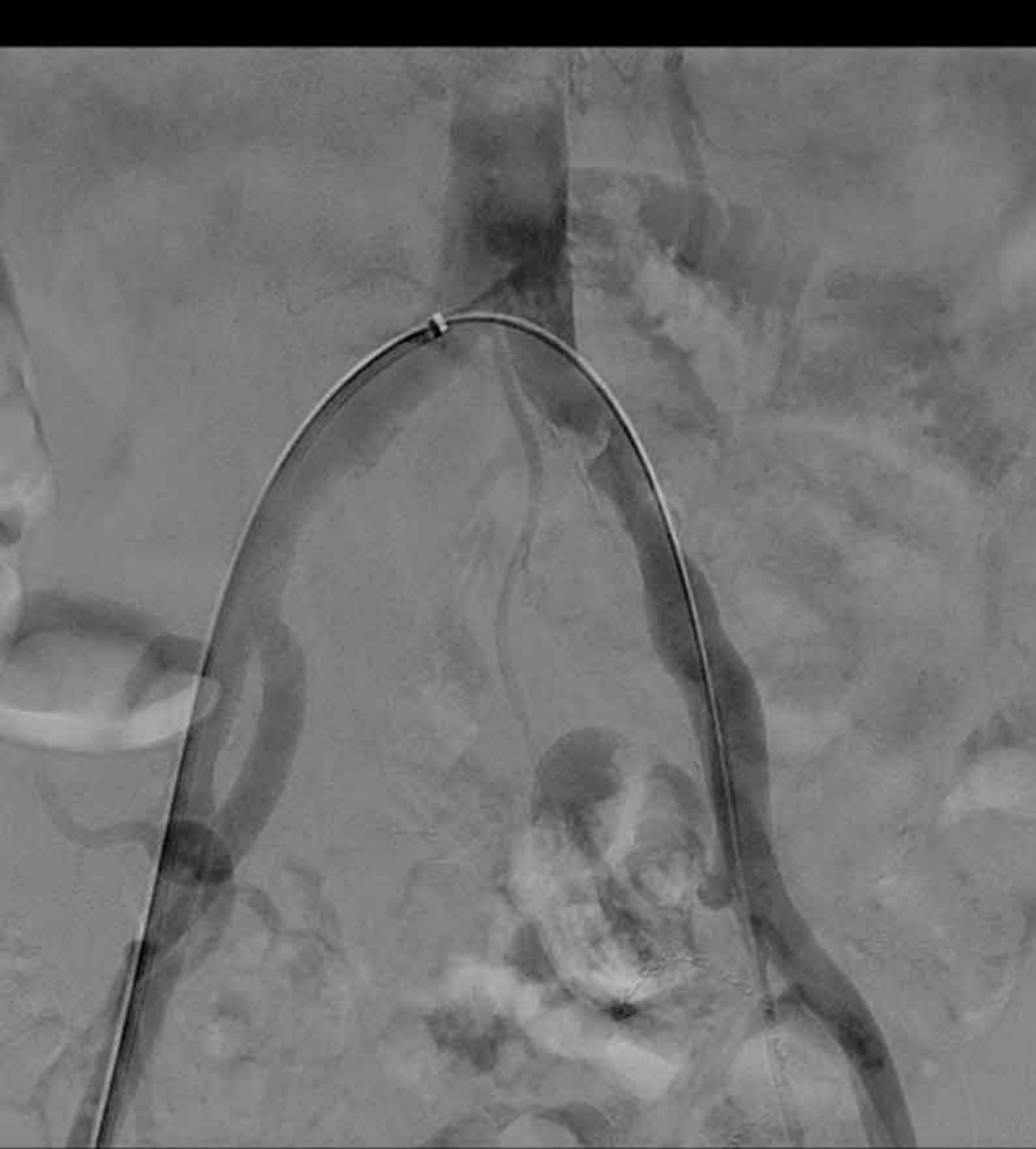

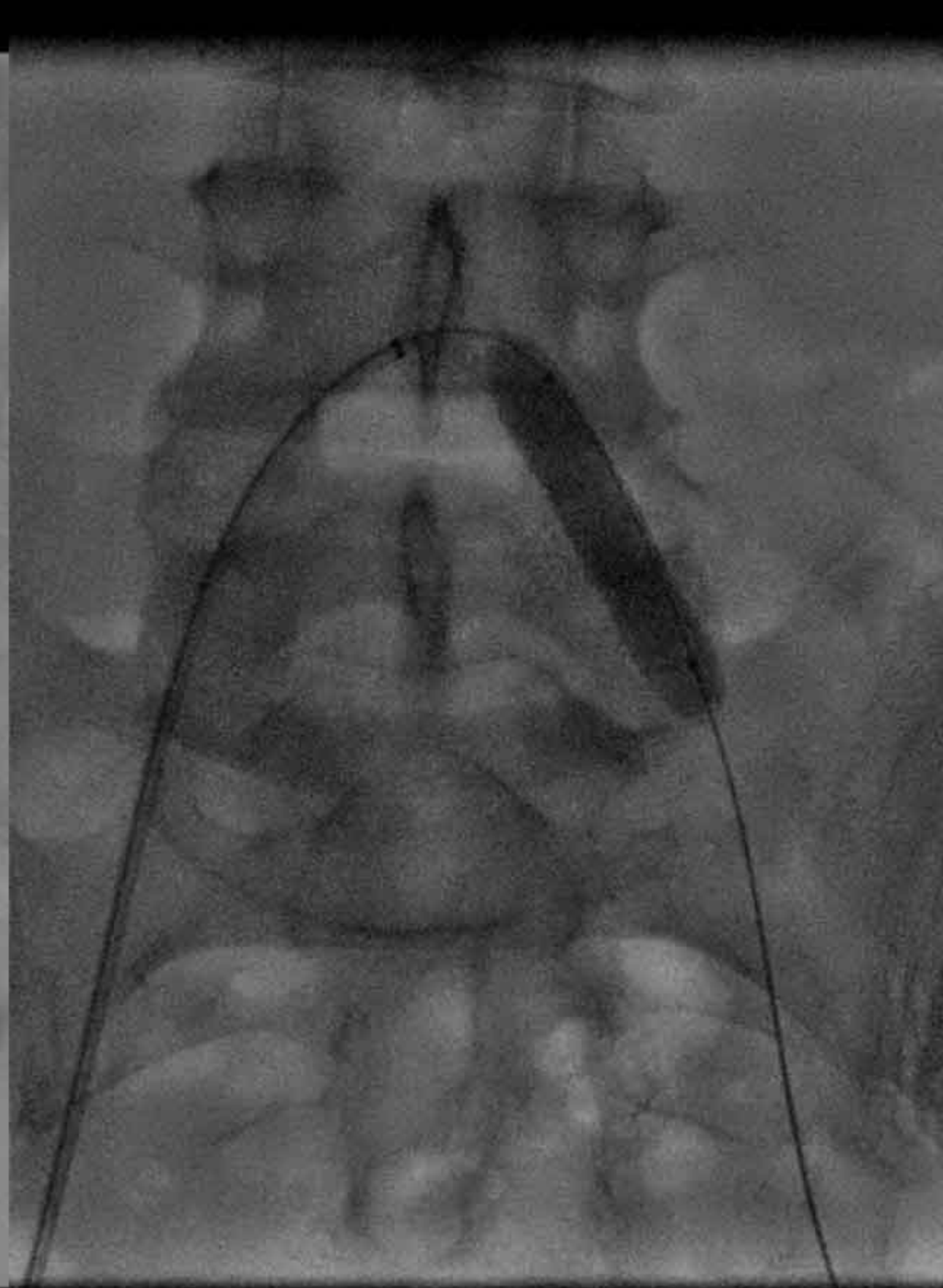

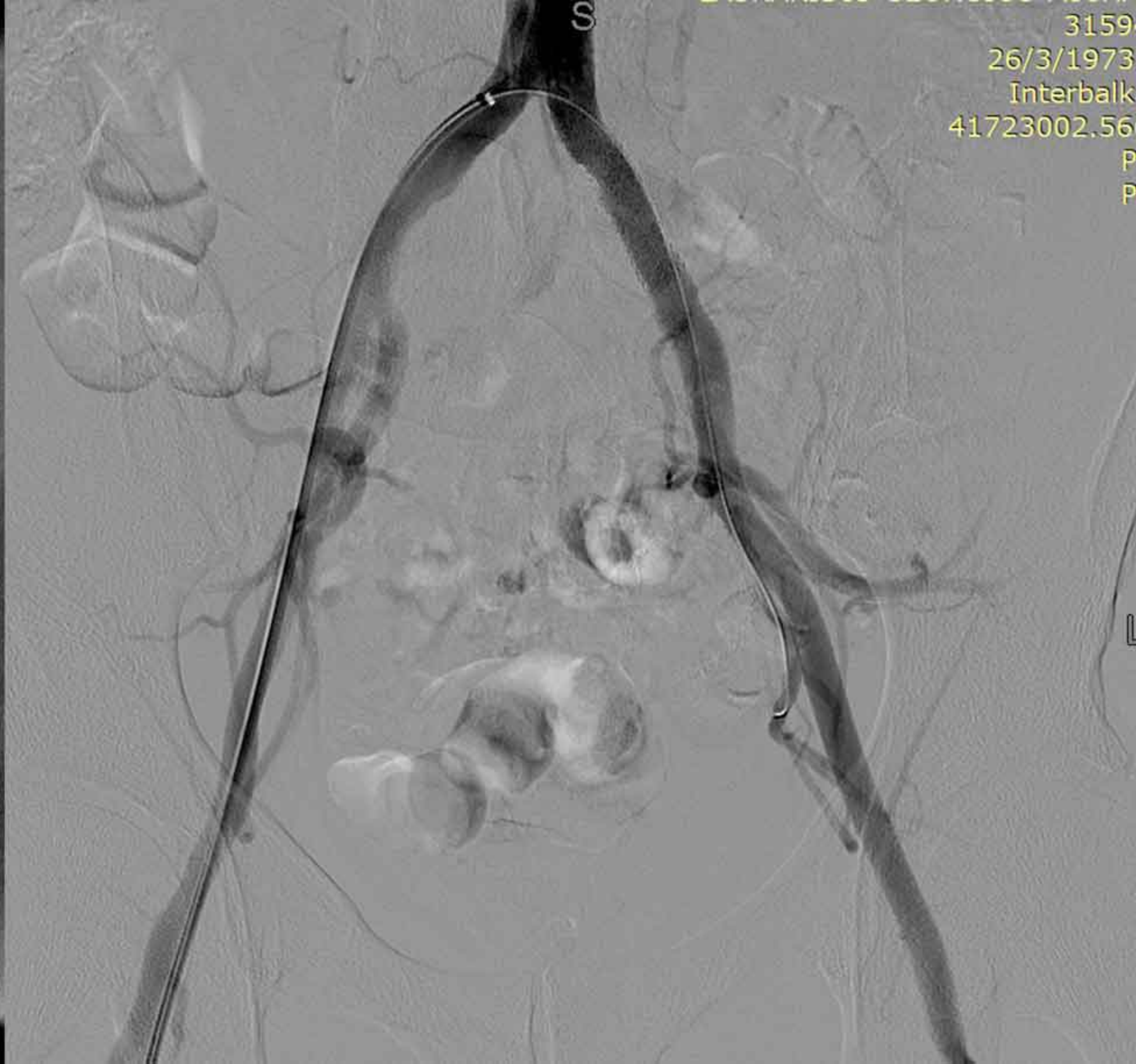

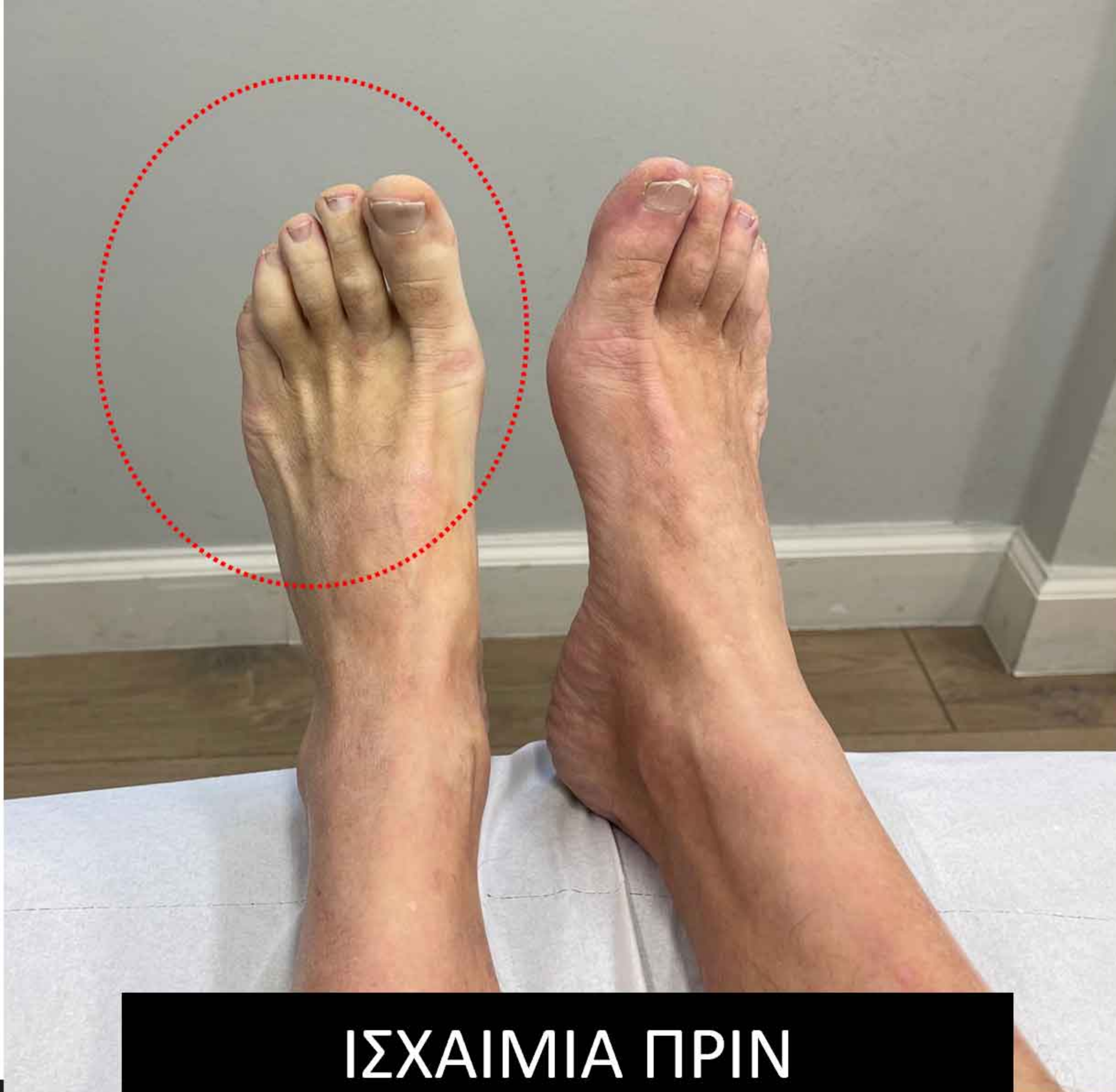

ΙΣΧΑΙΜΙΑ ΠΡΙΝ



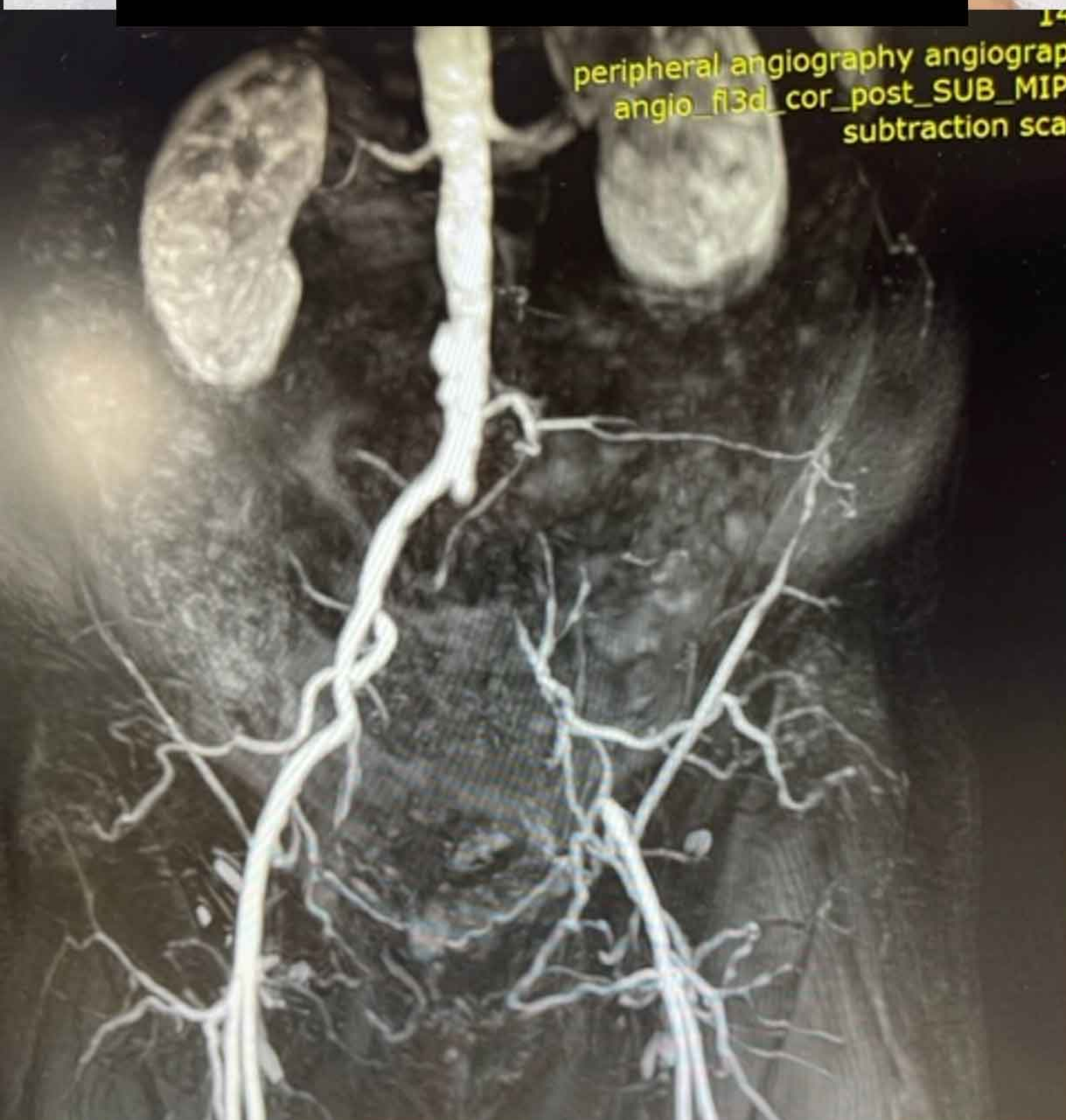

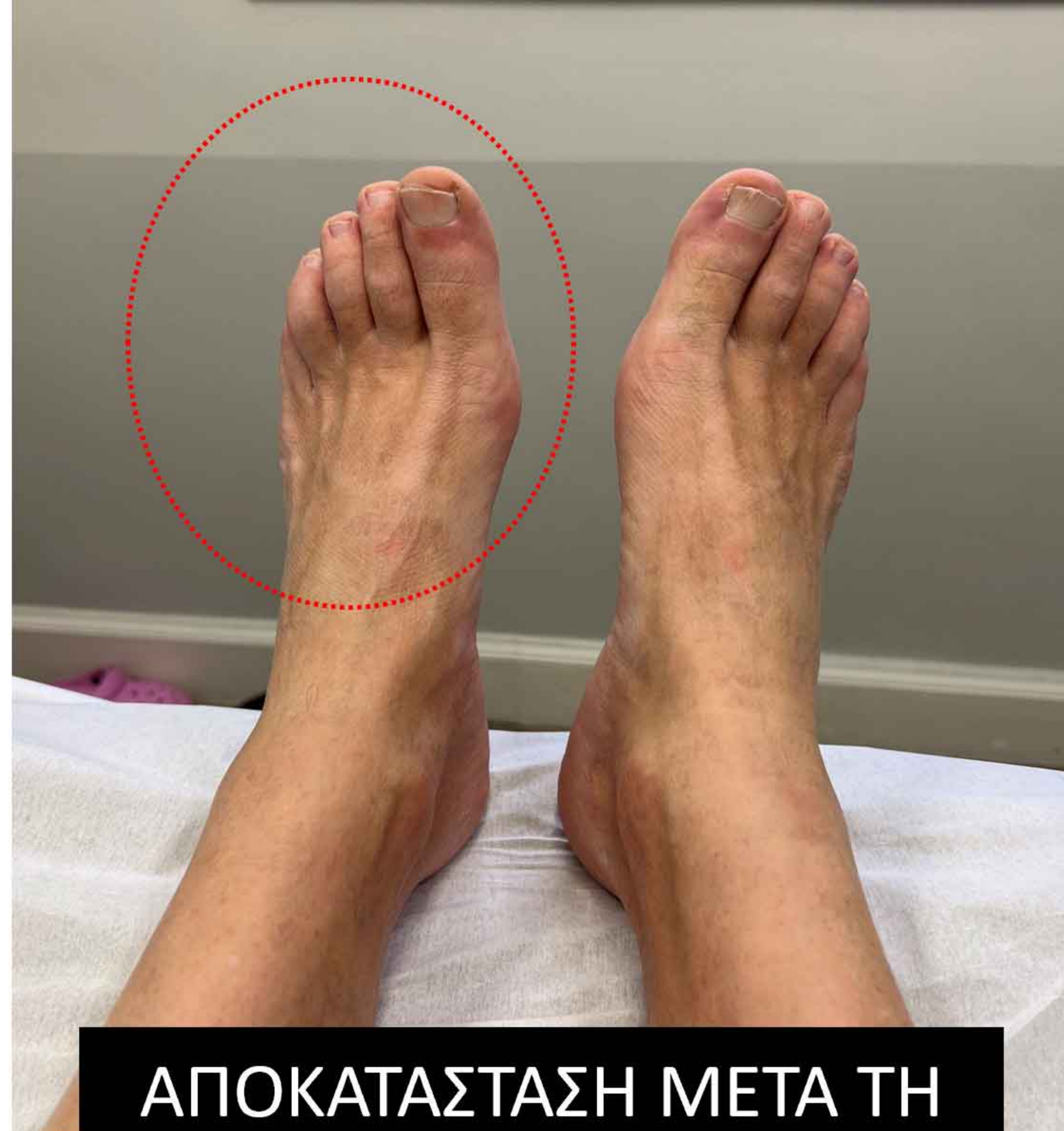

ΑΠΟΚΑΤΑΣΤΑΣΗ ΜΕΤΑ ΤΗ ΔΙΑΝΟΙΞΗ ΛΑΓΟΝΙΟΥ



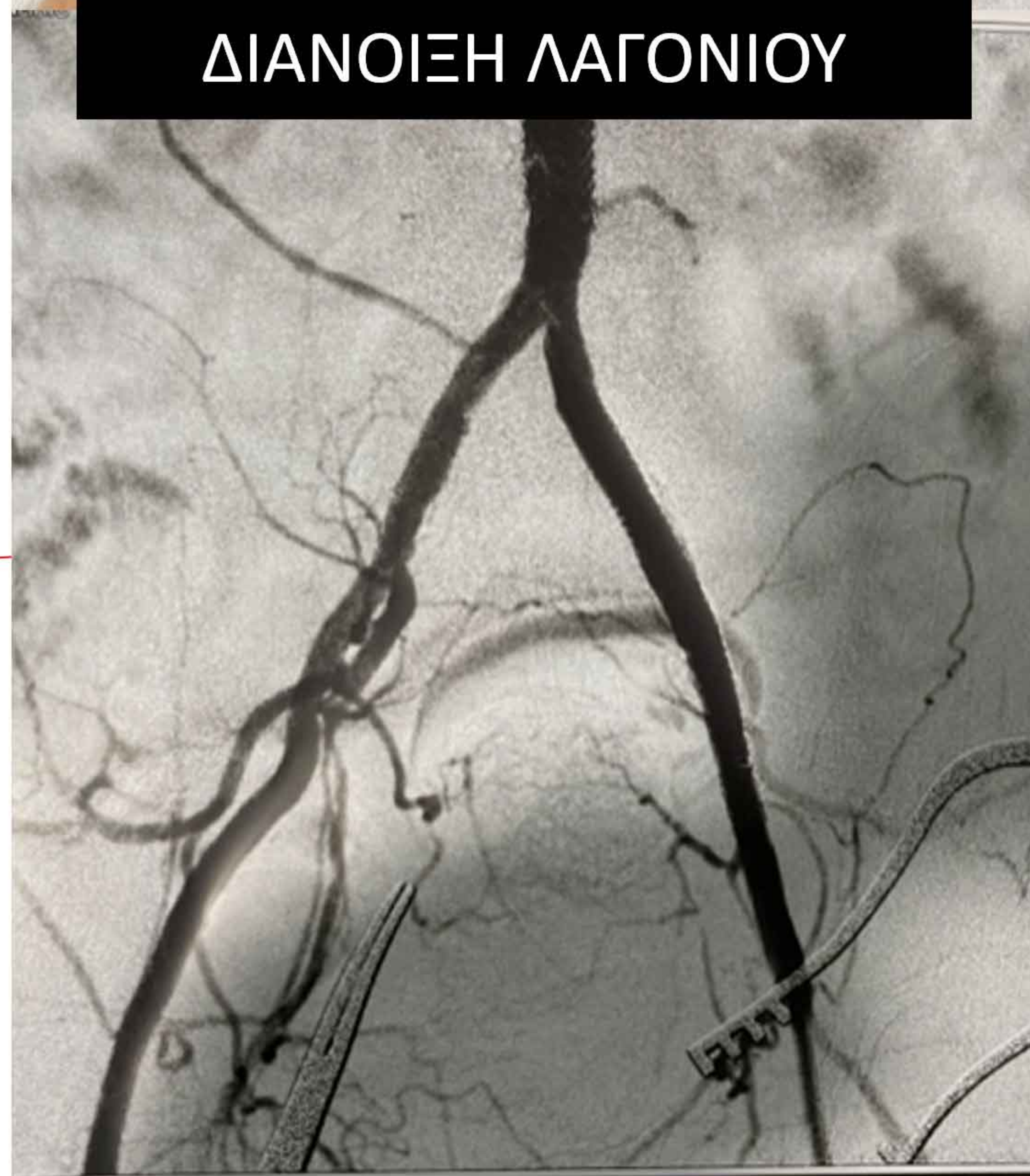

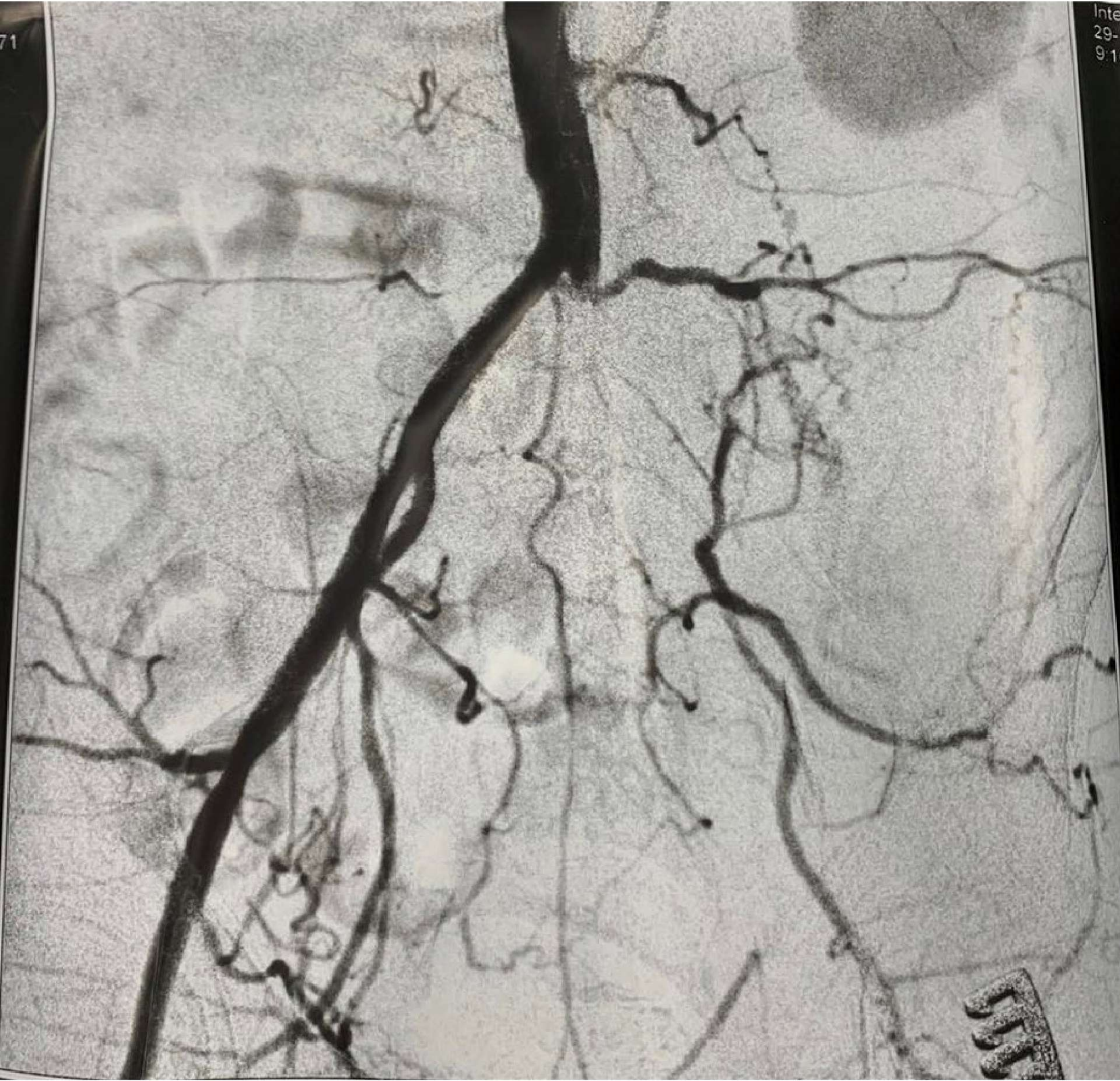

Intel-120
29-11-1971
9:10

ard

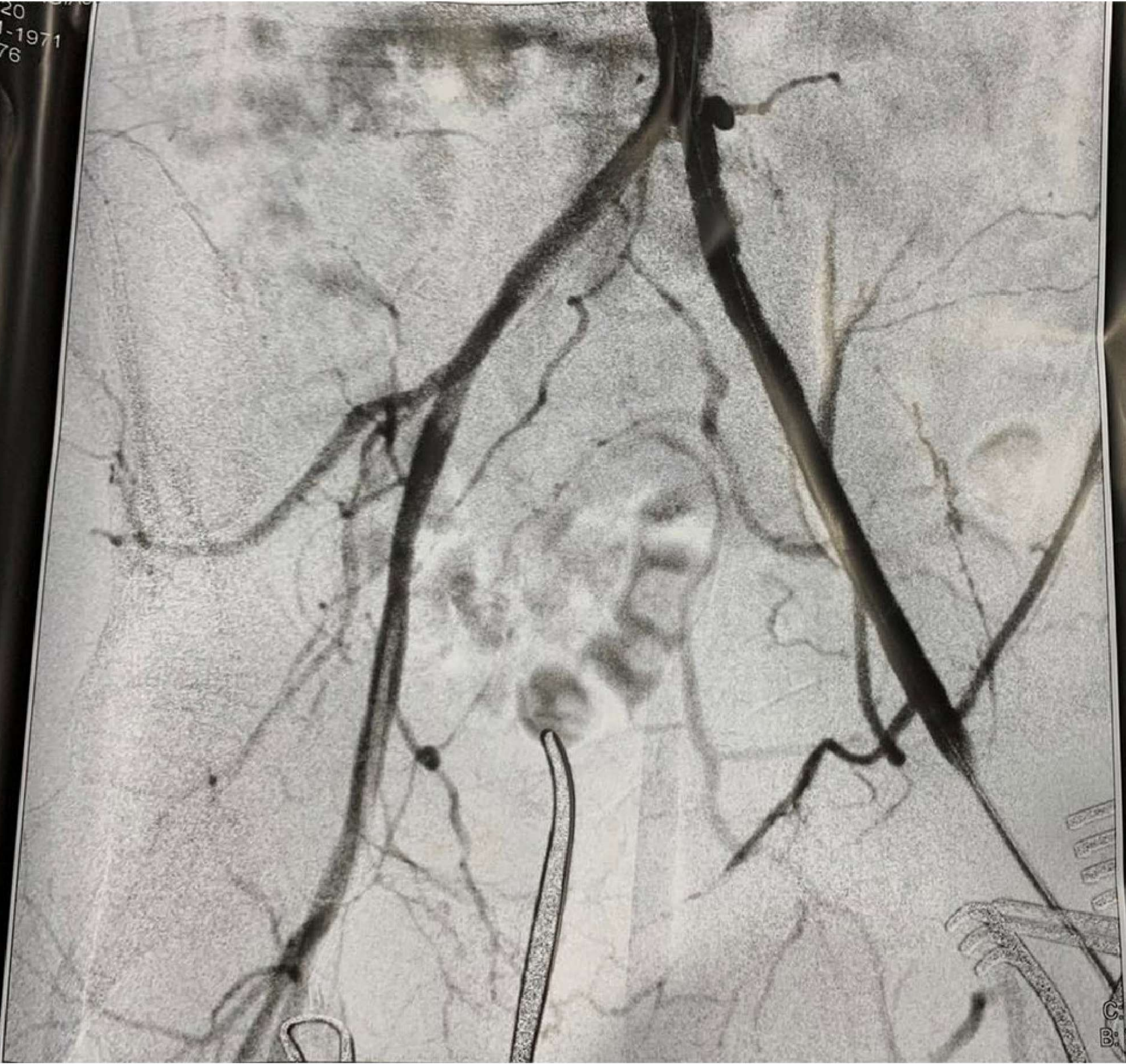

C: 120
B: 300

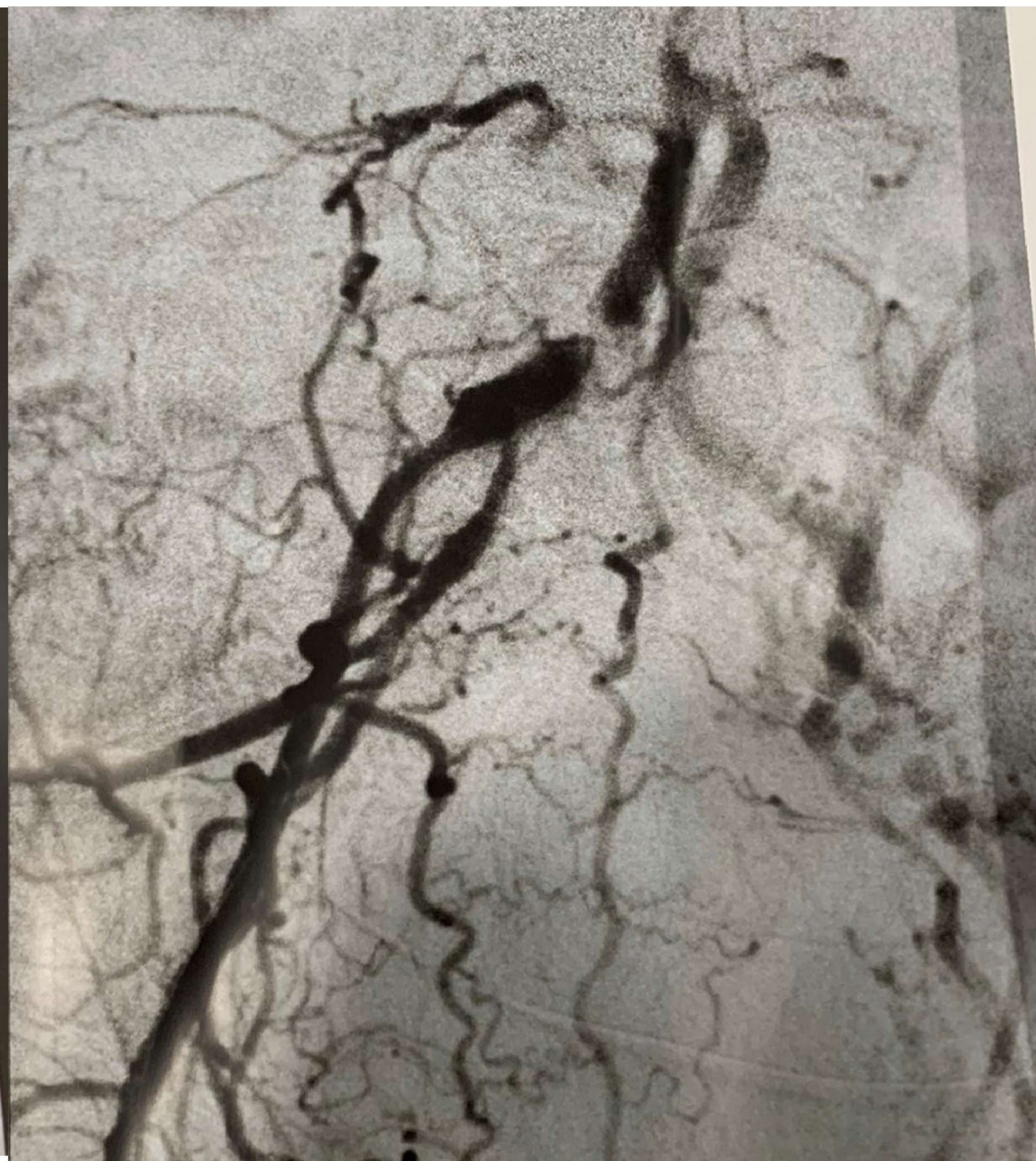

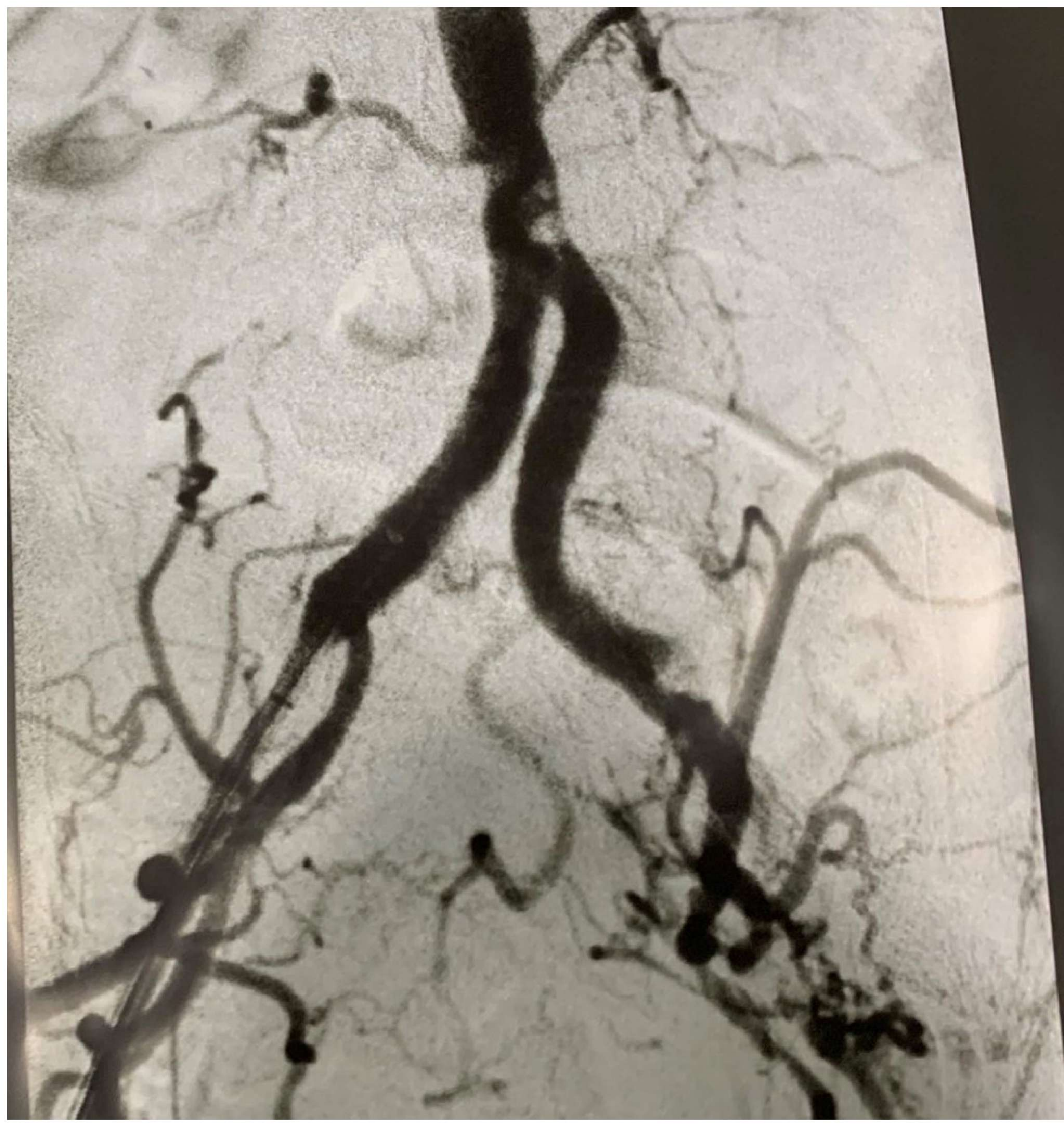

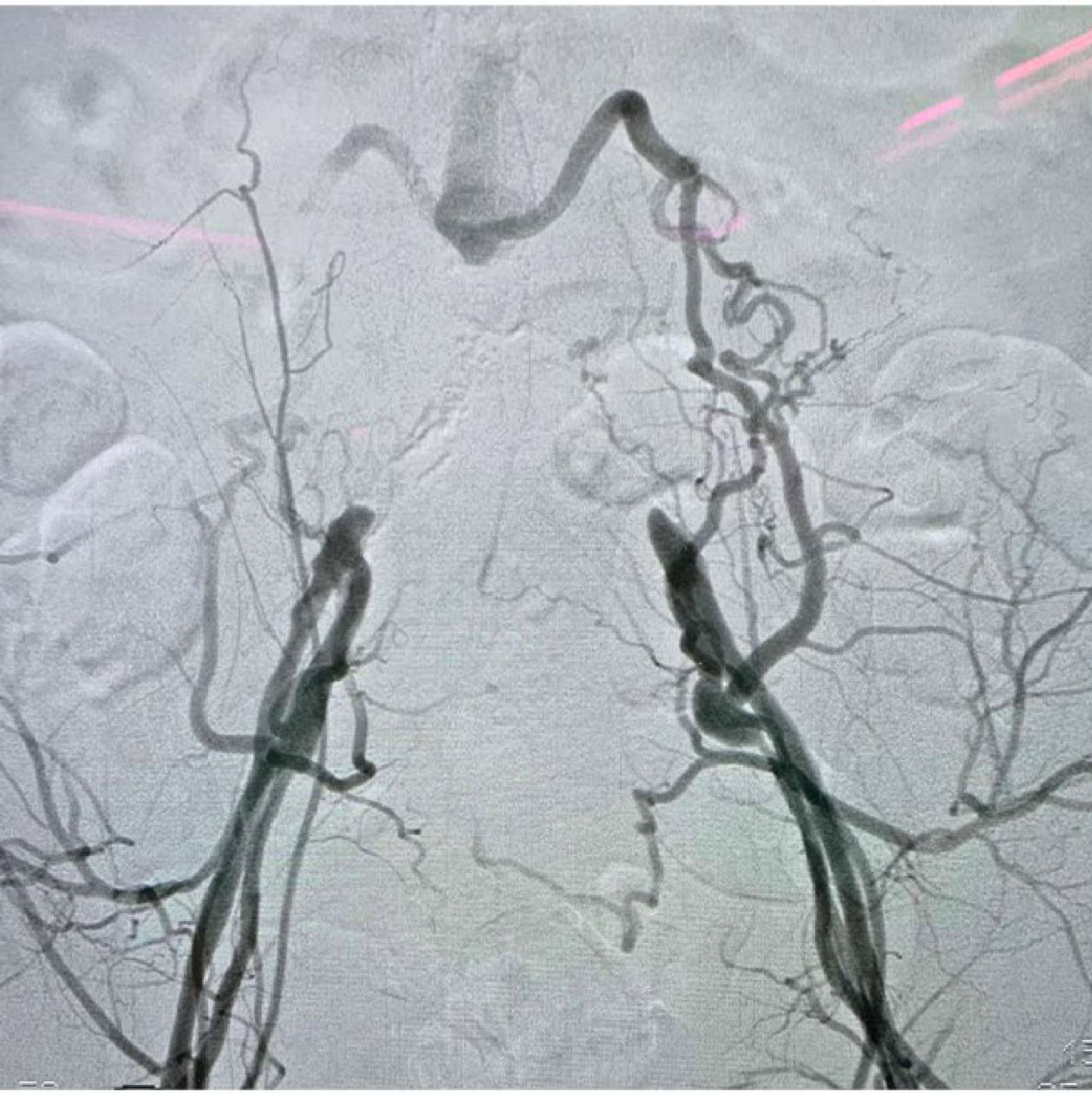

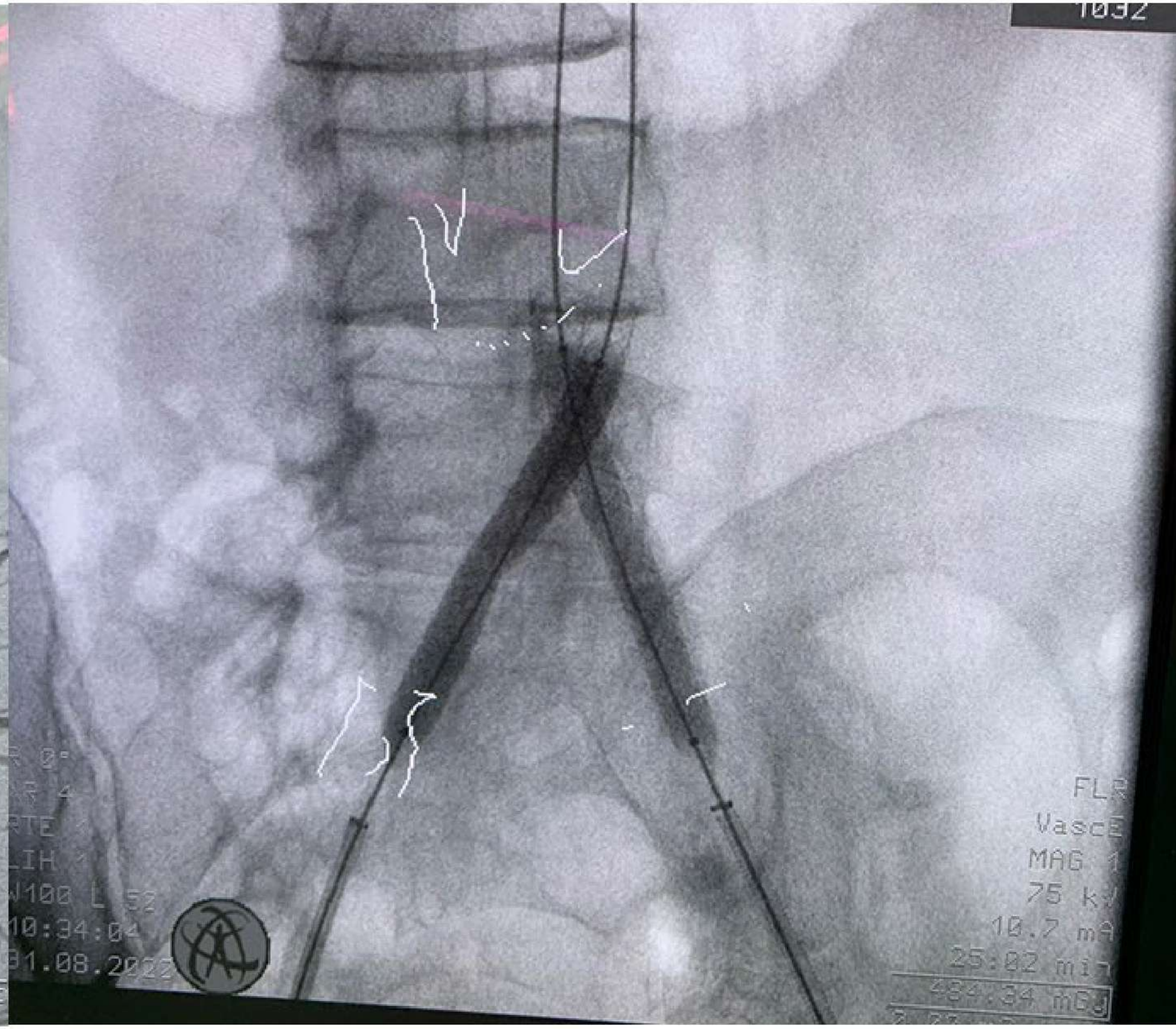

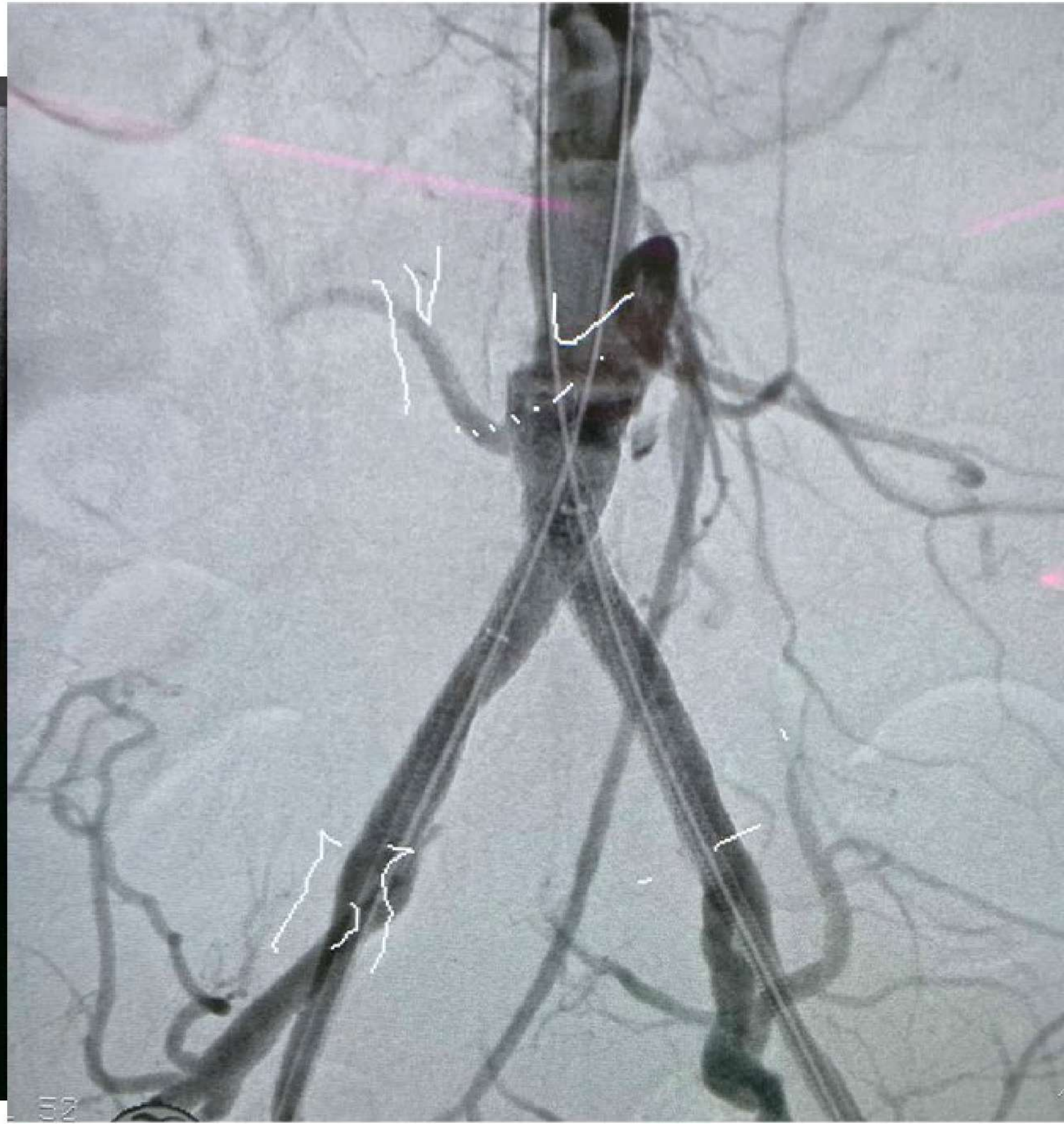

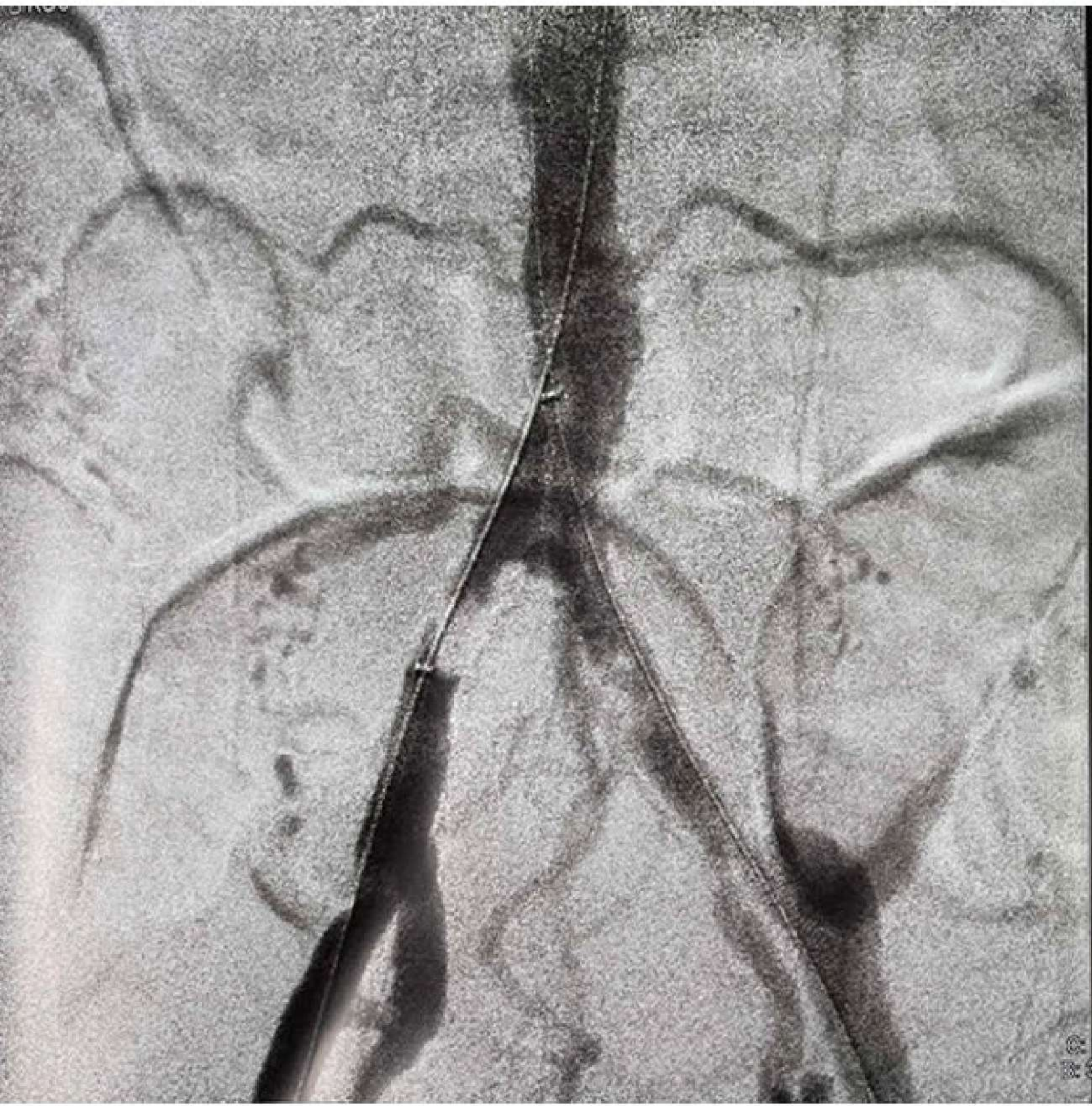

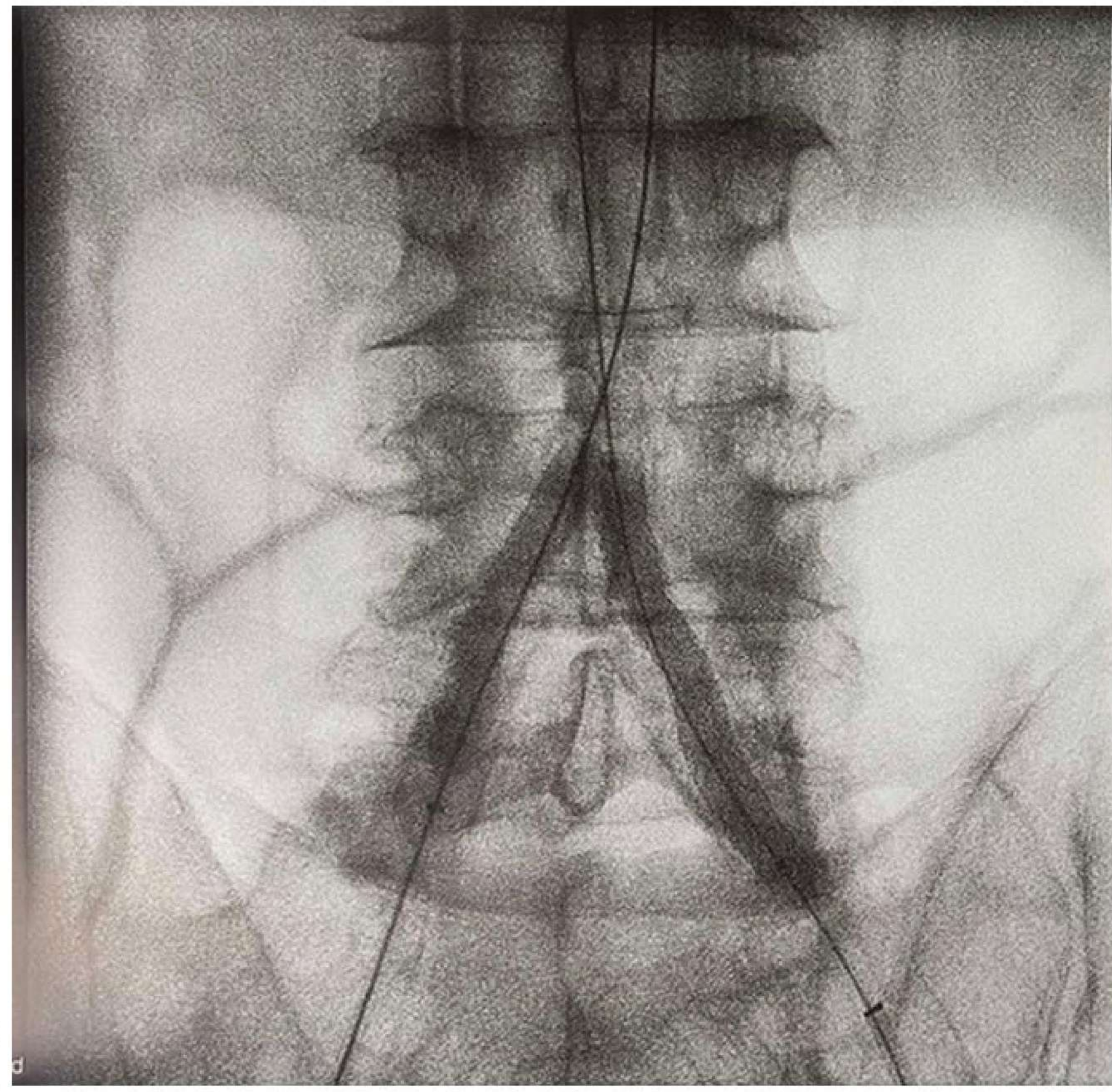

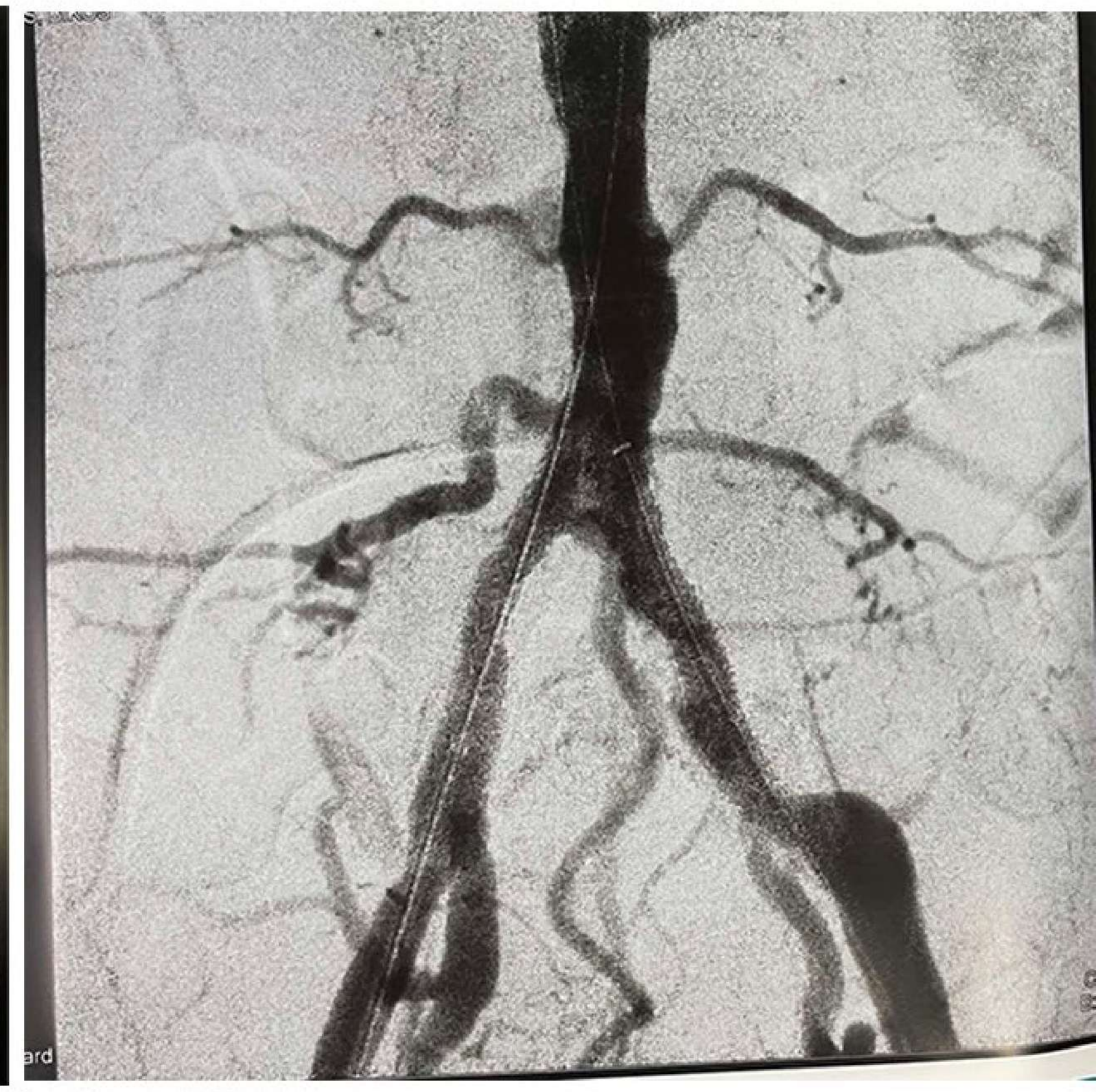

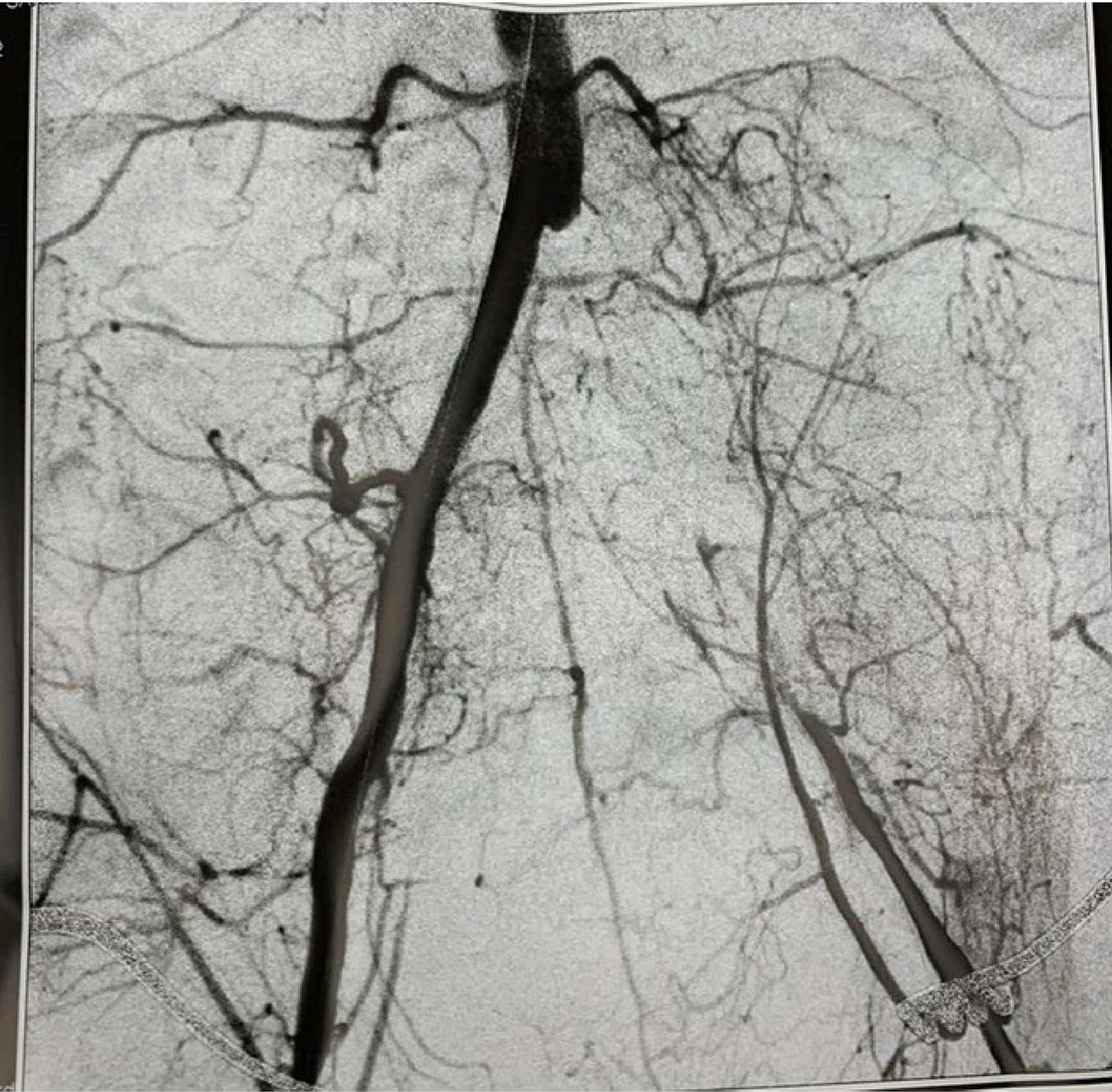

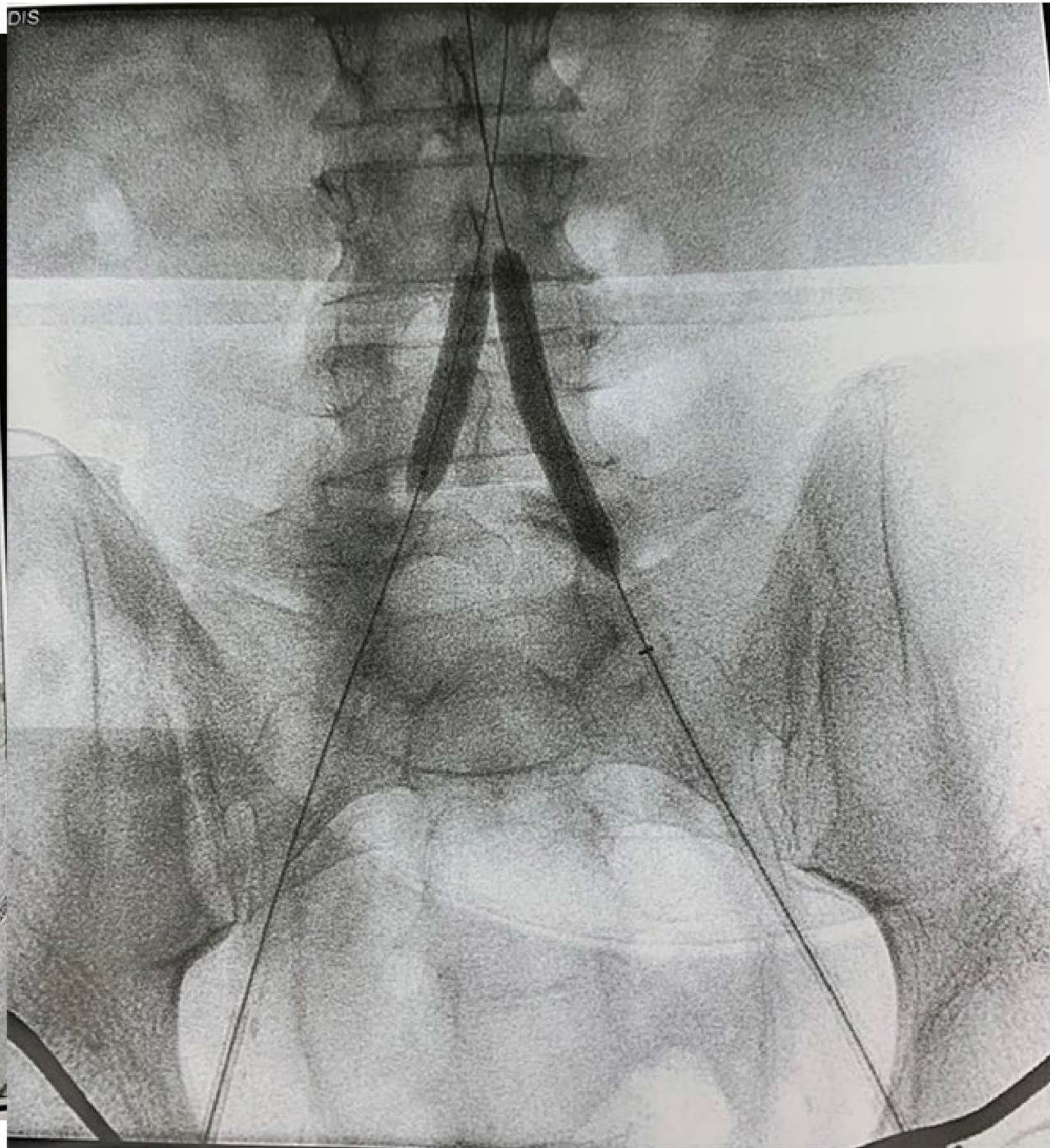

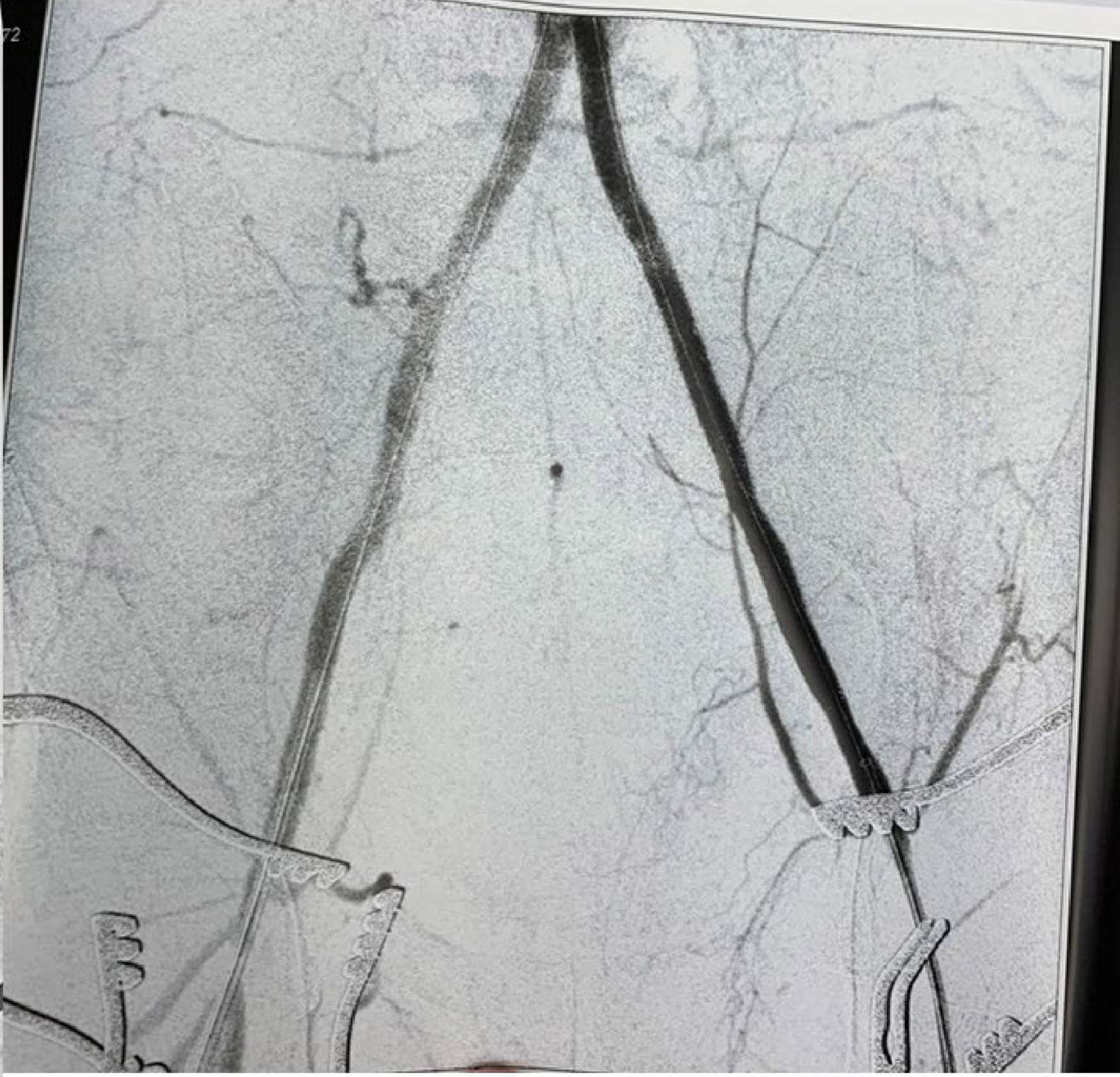

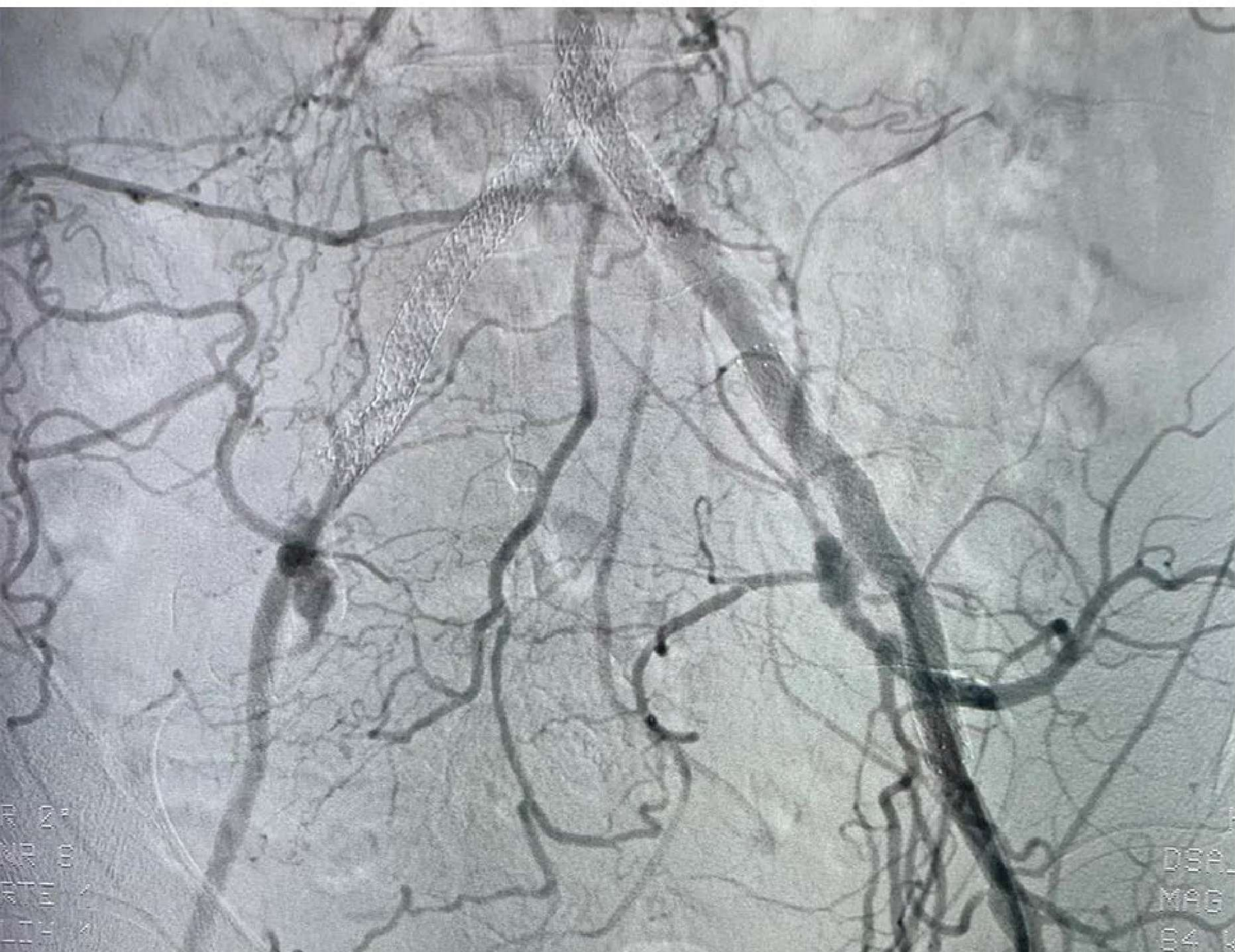

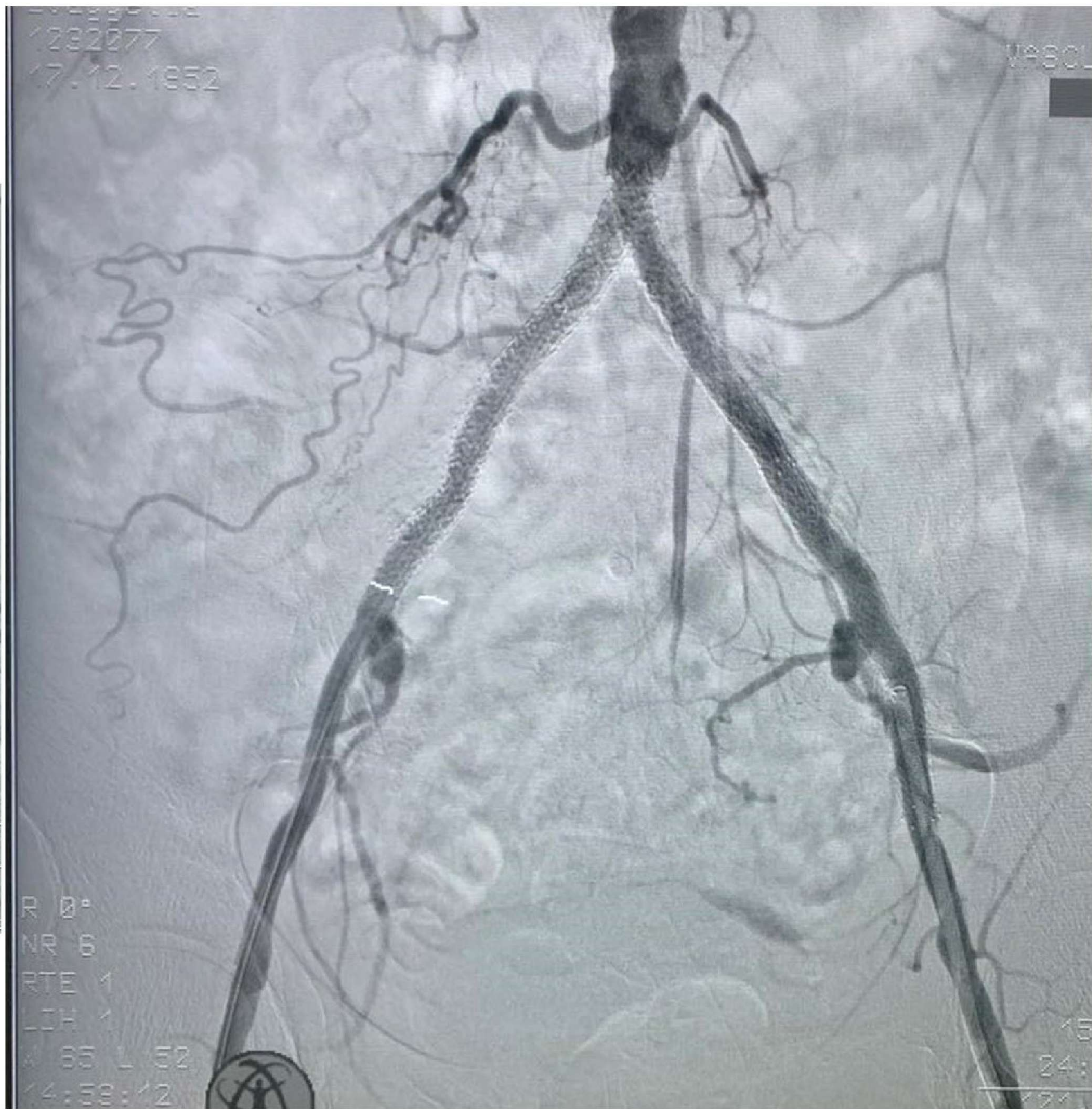

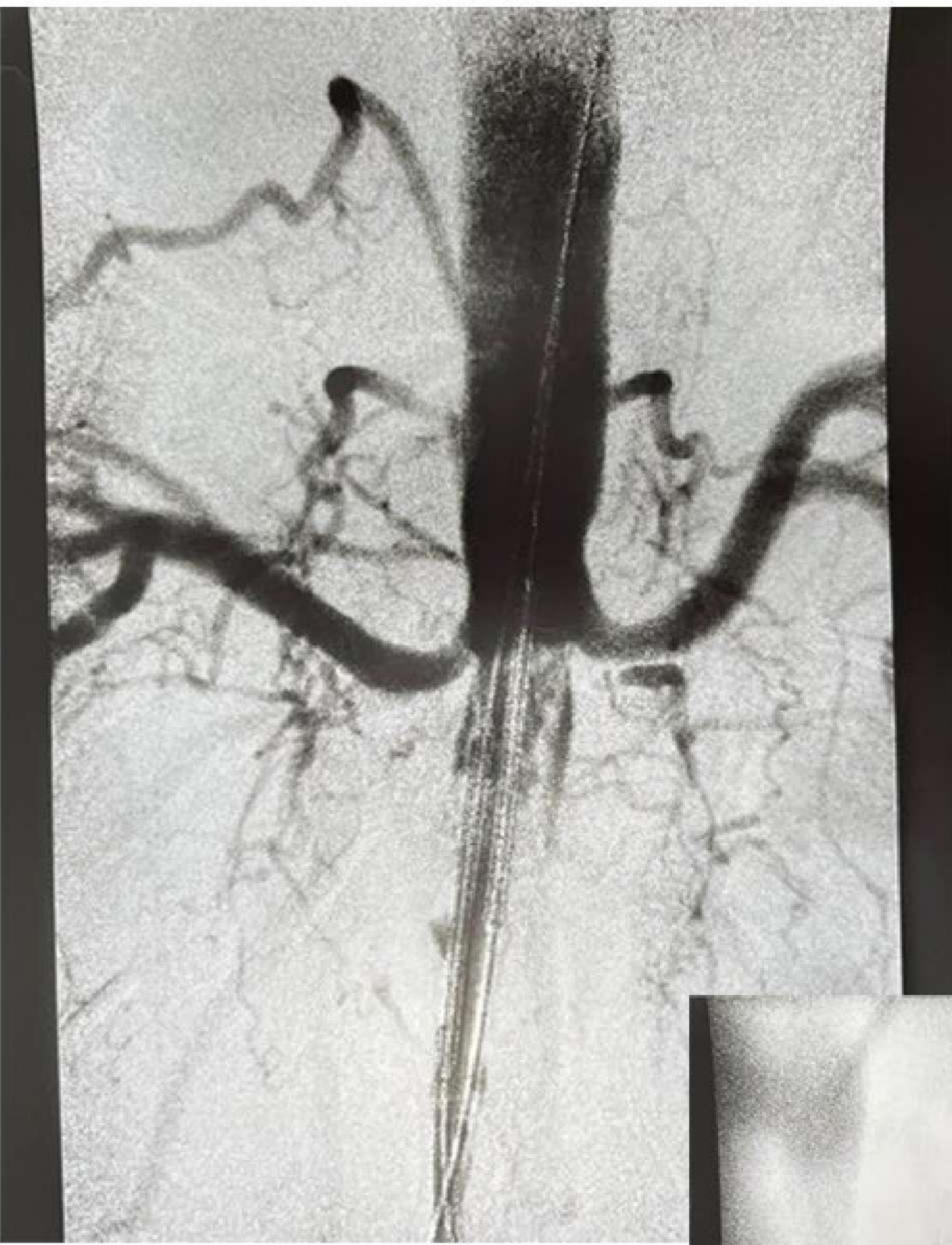

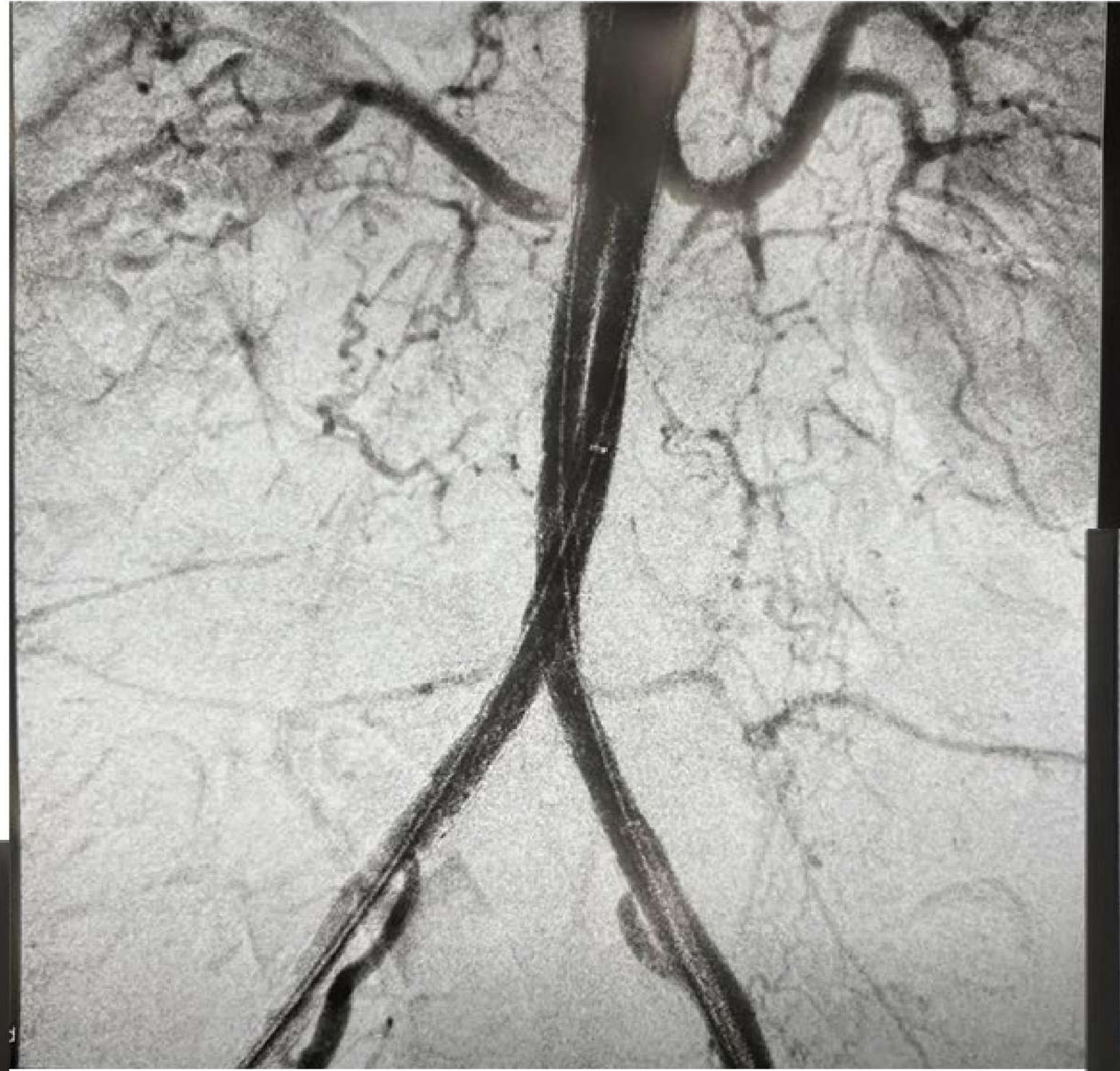

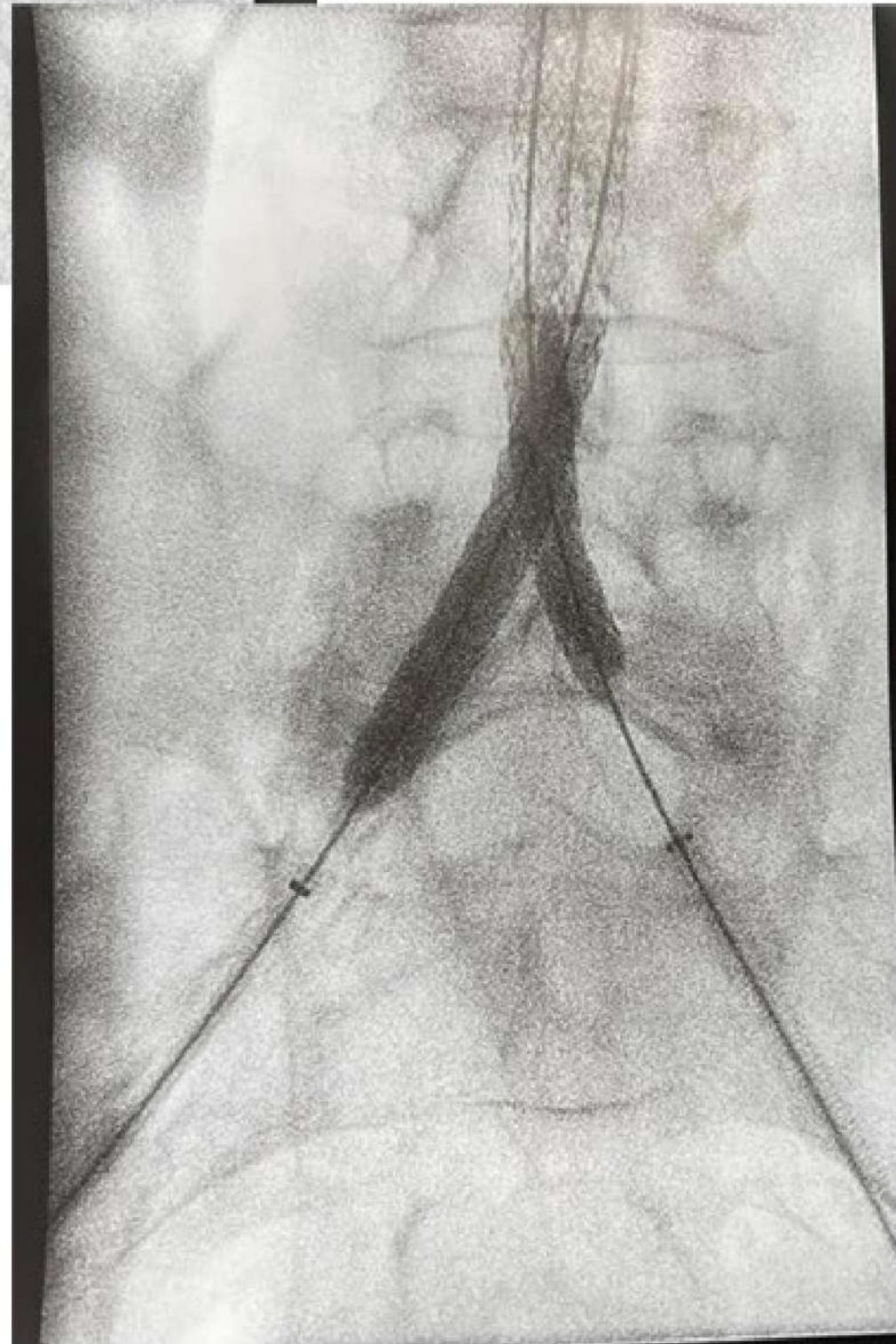

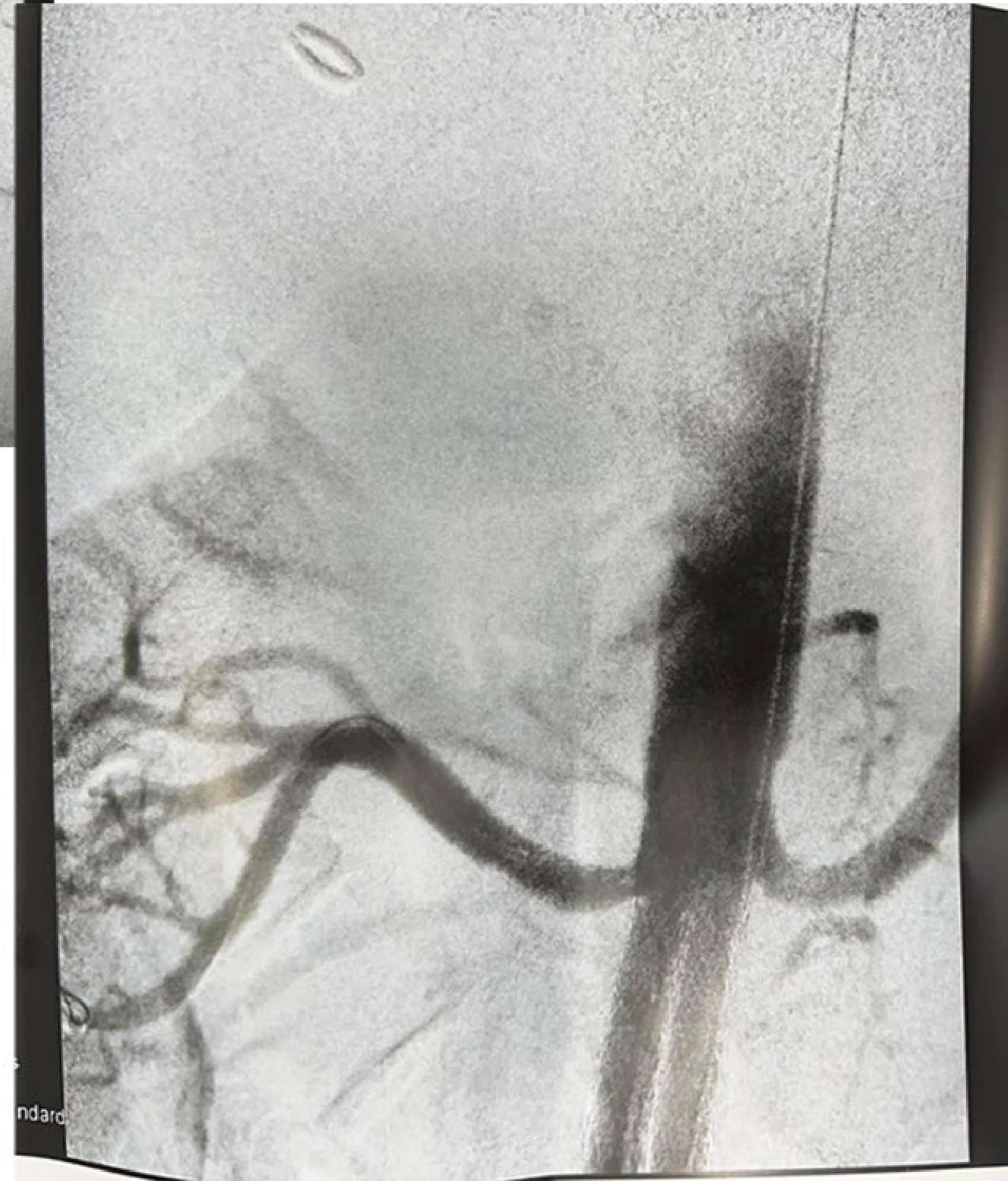

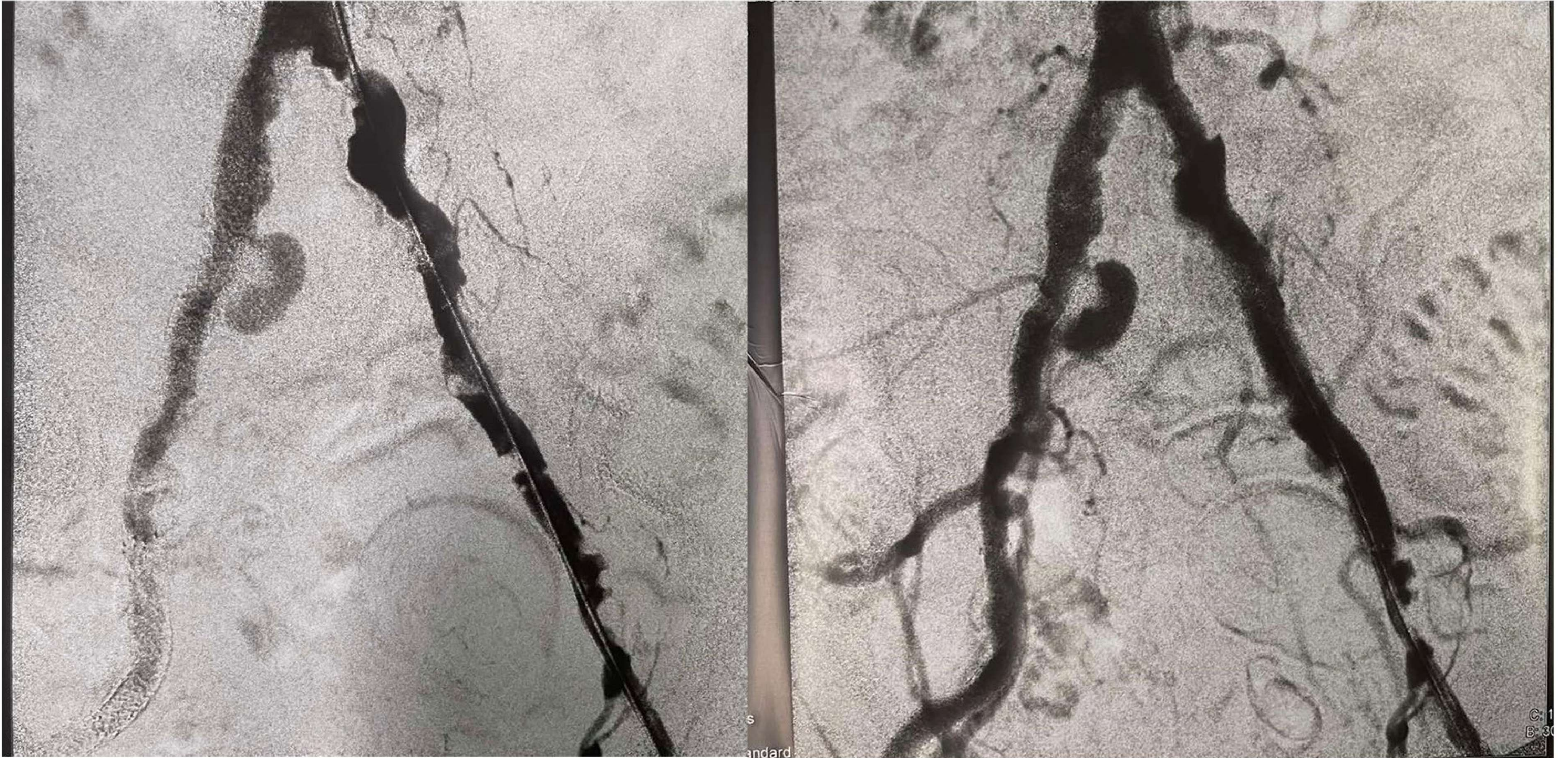

s
andard

© 1
B-30



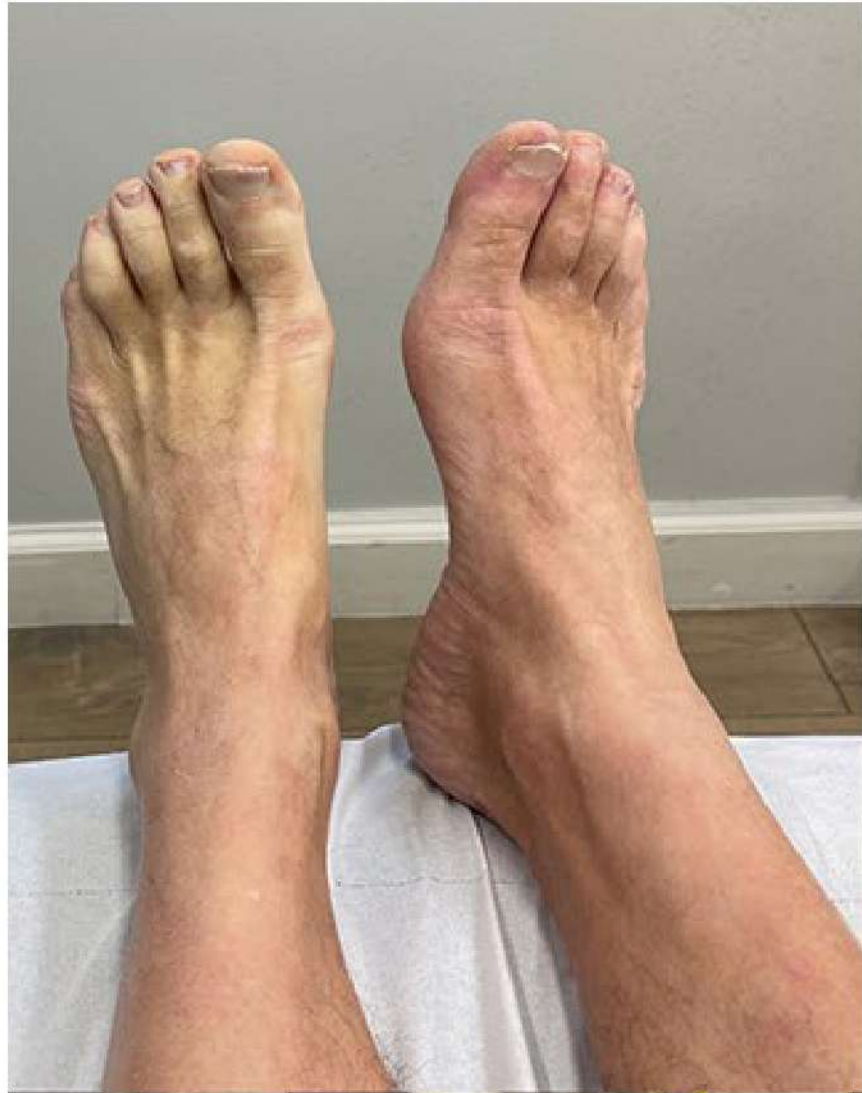

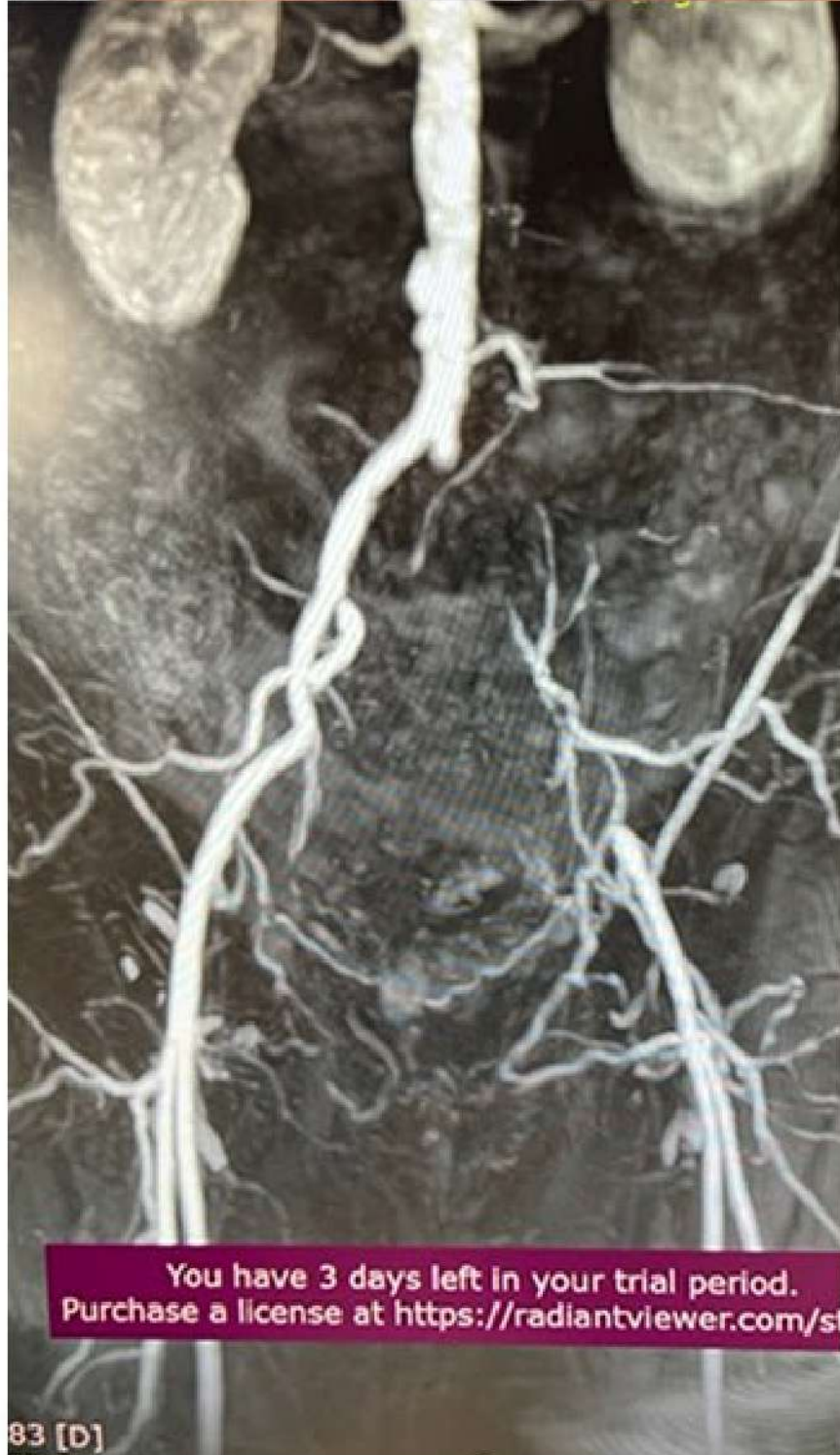

You have 3 days left in your trial period.
Purchase a license at <https://radiantviewer.com/st>

83 [D]



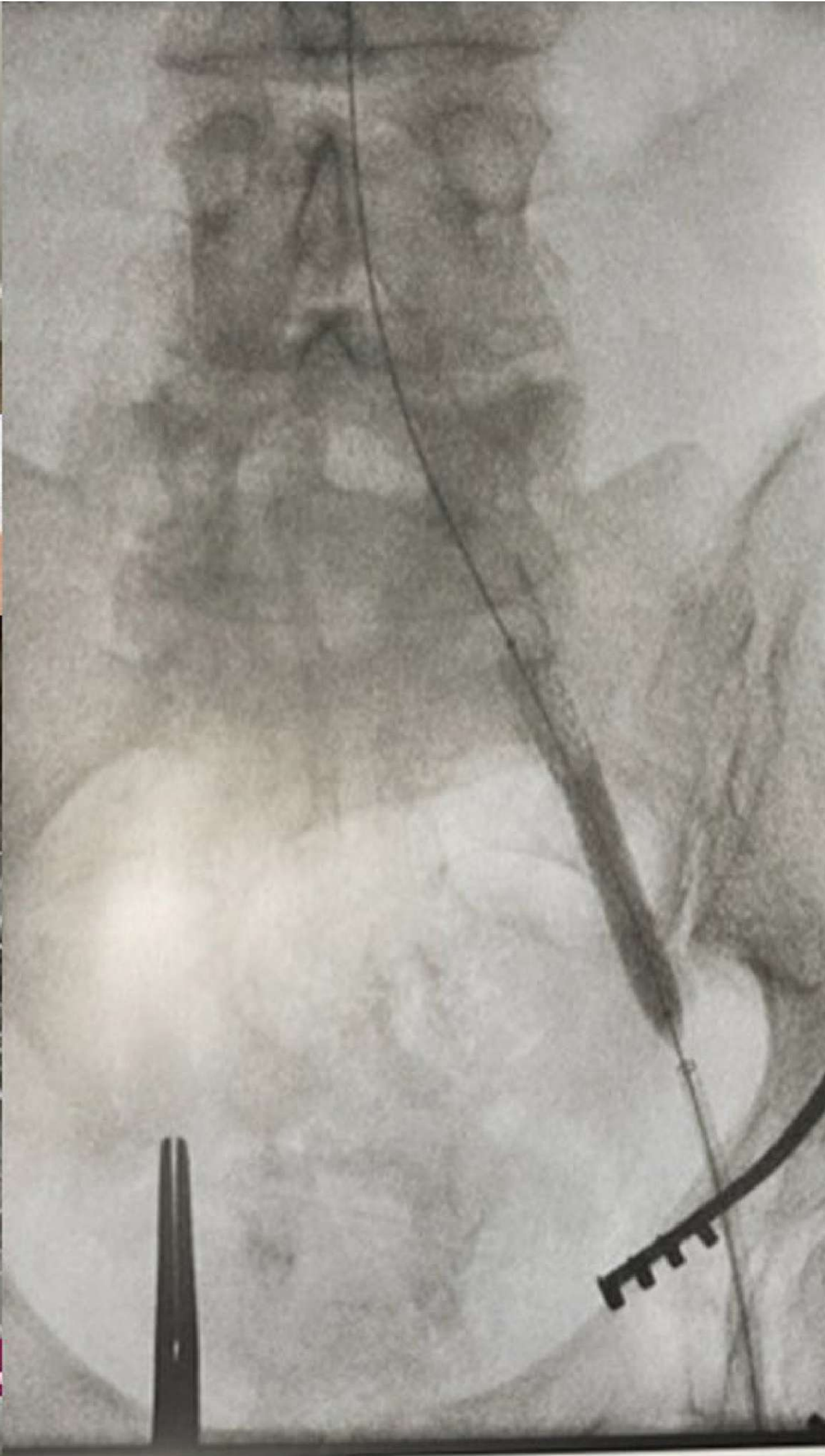

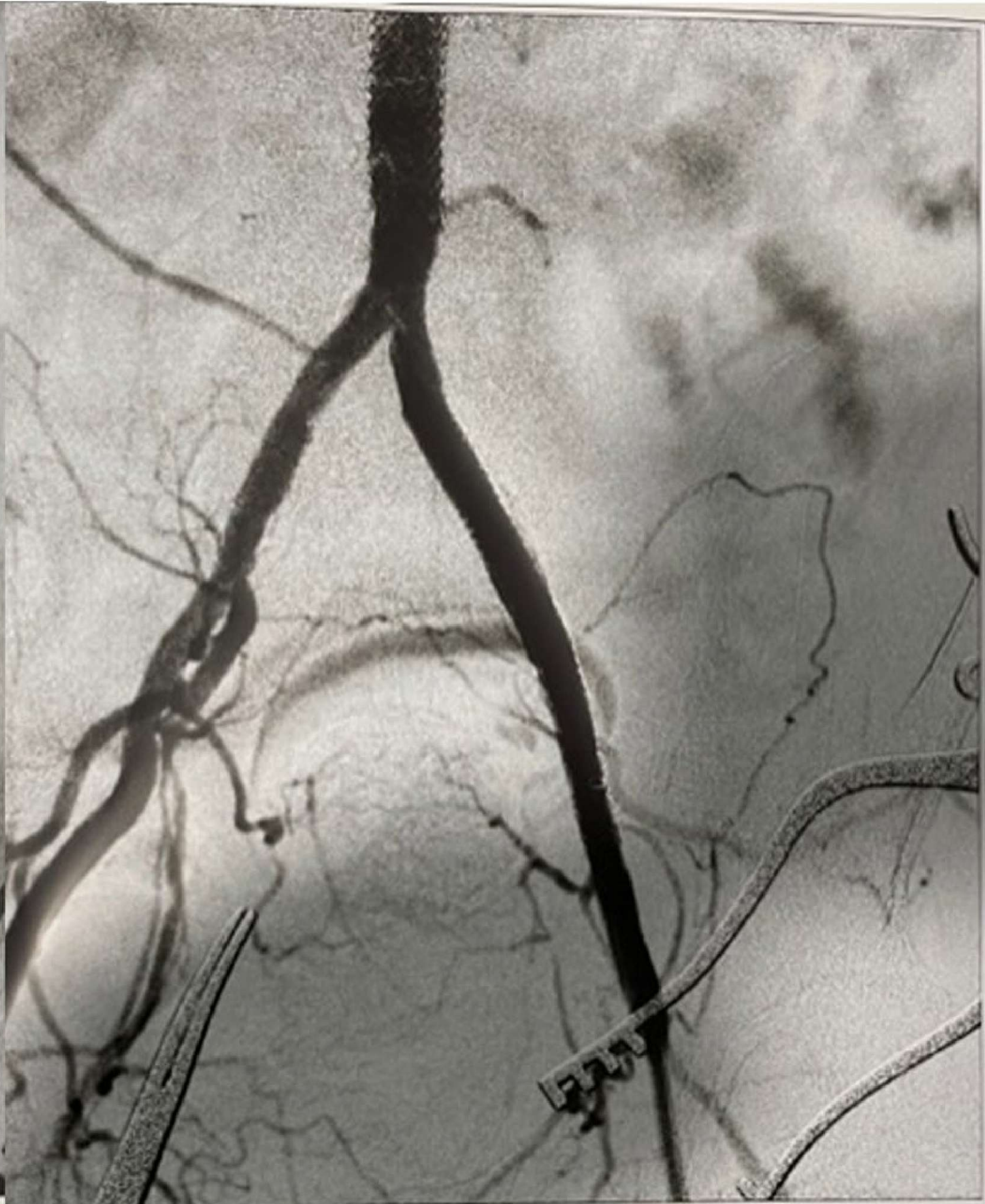

InterBalkan
MELAS
04-02-2022
10:45:31 AM

Mask#1
C: 120
B: 3000

